VASCULAR AND INTERVENTIONAL RADIOLOGY

C-arm cone-beam computed tomography in interventional oncology: technical aspects and clinical applications

Chiara Floridi · Alessandro Radaelli · Nadine Abi-Jaoudeh · Micheal Grass · Ming De Lin · Melanie Chiaradia · Jean-Francois Geschwind · Hishman Kobeiter · Ettore Squillaci · Geert Maleux · Andrea Giovagnoni · Luca Brunese · Bradford Wood · Gianpaolo Carrafiello · Antonio Rotondo

Received: 26 May 2014/Accepted: 16 June 2014/Published online: 11 July 2014 © Italian Society of Medical Radiology 2014

Abstract C-arm cone-beam computed tomography (CBCT) is a new imaging technology integrated in modern angiographic systems. Due to its ability to obtain cross-sectional imaging and the possibility to use dedicated planning and navigation software, it provides an informed platform for interventional oncology procedures. In this paper, we highlight the technical aspects and clinical applications of CBCT imaging and navigation in the most common loco-regional oncological treatments.

Keywords Interventional oncology · Cone-beam computed tomography · Imaging guidance · Percutaneous treatments · Embolization · Ablation

C. Floridi (⊠) · G. Carrafiello Radiology Department, Insubria University, Viale Borri 57, 21100 Varese, Italy e-mail: chiara.floridi@gmail.com

A. Radaelli Philips Healthcare, Woerden, The Netherlands

N. Abi-Jaoudeh · B. Wood Center for Interventional Oncology, National Institutes of Health, Radiology and Imaging Sciences, Bethesda, USA

M. Grass · M. De Lin Philips Research North America, Briarcliff Manor, USA

M. Grass · M. De Lin Philips Research, Hamburg, Germany

M. Chiaradia · H. Kobeiter Department of Radiology and Medical Imaging, Henri Mondor Hospital, Créteil, France

J.-F. Geschwind

Division of Vascular and Interventional Radiology, Johns Hopkins Hospital, Baltimore, USA

Introduction

Interventional oncology is a growing field offering new minimally invasive, image-guided treatment options for a variety of primary and metastatic solid tumors. Imaging is at the core of this approach and selection of the optimal diagnostic and interventional modalities is critical for a safe and effective treatment delivery [1]. Treatment options commonly involve either a selective intra-arterial administration of cytotoxic drugs or radioactive microspheres combined with blood-depriving embolic agents (embolotherapy), or thermal destruction via a percutaneously inserted ablation device [2].

E. Squillaci Department of Diagnostic and Molecular Imaging, Interventional Radiology and Radiotherapy, University Tor Vergata, Rome, Italy

G. Maleux Department of Radiology, Leuven University Hospitals, Louvain, Belgium

A. Giovagnoni Department of Radiology, University of Ancona, Ancona, Italy

L. Brunese Department of Radiology, University of Molise, Campobasso, Italy

A. Rotondo Department of Radiology, Seconda Università degli Studi, Naples, Italy Two-dimensional (2D) angiography is the main imaging technique during embolotherapy. However, its intrinsic 2D nature and low-contrast resolution may render tumor and feeding arteries visibility challenging. Multiple angiograms in different views are required with subsequent increase in radiation exposure and procedural time or decrease in accuracy of intended selective delivery. Hybrid angiographic systems combined with computed tomography (CT) or magnetic resonance imaging (MRI) scanners have been used to bridge the gap between diagnostic and interventional imaging. These options offer excellent intraprocedural soft-tissue, MRI [3], and tumor and vascular depiction, CT [4] but associated costs and workflow considerations have limited their widespread adoption.

The most widely used imaging modalities to guide percutaneous tumor ablation are ultrasound and conventional CT. Ultrasound offers a versatile imaging technology for liver and kidney tumor ablation with real-time imaging. However, tumor and needle or antenna visibility are often suboptimal for deep locations and/or large patients. Lesions are obscured by gas bubble or ice-ball formation during thermal ablation. Electromagnetic tracking of ablation devices and fusion between real-time ultrasound and preprocedural CT, MRI or PET/CT have shown to facilitate targeting of lesions that are sonographically invisible [5]. This solution requires dedicated software, hardware and disposables, and does not solve the limitations related to ultrasound for direct thermal ablation monitoring. CT guidance offers intra-procedural volumetric imaging with usually superior lesion and peritumoral environment visibility [6]. Contrast-enhanced CT can be used for planning and for monitoring of the ablation zone. Due to limited possibility of gantry tilting, the use of CT to target lesions that require multiple-angulated trajectories may be challenging. In addition, real time requires CT fluoroscopy which is not always available and leads to a significant increase in radiation exposure to the patient and operator. PET/CT and MRI guidance are emerging options for percutaneous tumor ablation, offering real-time imaging, excellent tumor visibility and novel approaches in ablation monitoring [7, 8]. However, limited accessibility and increased associated costs have currently limited the use of these modalities to dedicated centers and research institutions.

C-arm cone-beam computed tomography (CBCT) is a new imaging technology that enables acquisition of crosssectional imaging with modern angiographic systems equipped with a flat panel detector [9]. Volumetric tomographic images can be combined and co-displayed with conventional 2D angiographic imaging and dedicated software during interventional procedures to plan treatment, navigate/position the catheter or device, monitor the treatment, and assess the final result or verify margins. In this paper, we highlight the technical aspects and clinical applications of CBCT imaging and navigation and explore its utility for common loco-regional oncological treatments.

Technique

Acquisition and injection protocols

CBCT imaging is based on a rotational projection acquisition using the motorized C-shaped gantry (Fig. 1) [10]. To enable tomographic reconstruction, X-ray projection images of the object are acquired along a circular path covering at least 180° rotation. The target area is positioned in the center of rotation (isocenter). Volumetric CBCT images are obtained using 3D cone-beam image reconstruction [11]. The motion path includes an acceleration and deceleration phase encompassing a phase of constant speed of 30-60° per second (s) and projection acquisition is performed in pulsed mode. A complexity for tomographic reconstruction on interventional C-arm systems is the need to accurately measure the true system position, which needs to be taken into account during back-projection. This is determined from the geometric calibration [12]. For abdominal imaging, typical tube parameters are 5-10 ms pulses per projection at 120 kV tube voltage including copper filtration with frame rates of 30-60 frames per sec. Recent detectors cover a planar region of 30×40 cm at a high spatial resolution up to $150^2 \,\mu\text{m}^2$ [12]. Projection acquisition includes the use of one-dimensional anti-scatter grids to suppress scattered photons. To generate images with CT like quality, Parker weighting and correction methods (e.g. projection truncation, scatter, and beam hardening) need to be included. Cone-beam filtered backprojection is applied as image reconstruction [10]. Patient dose considerations result in practical CBCT spatial resolution of the order of $0.5 \times 0.5 \times 0.5 \text{ mm}^3$, which are



Fig. 1 CBCT imaging is based on the rotation of a C-arm equipped with a flat panel detector (*left image*) around the patient. 2D projections are acquired (*right image*) and reconstructed to generate a 3D volumetric data set

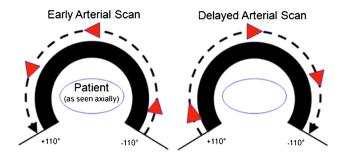

Fig. 2 Schematic representation of a dual-phase CBCT acquisition as it is used for TACE procedures

achieved by adapting the focal spot size, detector readout resolution, and the reconstruction filter. The decrease in the rotation time of the C-arm systems in recent years from almost 20 s down to 3–4 s enables multi-phasic acquisitions of contrast studies, as they are used in liver or brain studies today [13, 14] (Fig. 2).

Patient preparation and equipment setup

The patient should be positioned on the angiographic table so that the anatomy of interest can be included in the CBCT field of view (FOV = $25 \times 25 \times 19$ cm) and that the C-arm can rotate around the patient with the flat panel detector in landscape mode. Off-center patient positioning should be considered especially for patients with lesions at the periphery, obese patients or with marked hepatomegaly. Satisfactory offset (off-midline, to include skin entry) should be taken into account for percutaneous procedures.

Ceiling-mounted monitors and radiation shields should be arranged so that they can be promptly moved and CBCT imaging can be performed safely. Contrast injector and other devices such as ECG box, infusion poles, blood pressure cuffs, etc. should be positioned caudally from the C-arm to keep clear from the rotation trajectory. Long cables with low radio-opacity should be used to allow unobstructed longitudinal table movements. Any object in the CBCT FOV, including jewelry, ECG leads or other radiopaque sensors, should be removed or repositioned. Armrest accessories are recommended if available to improve patient comfort during CBCT imaging, but should not obstruct rotational movements [15].

Radiation exposure

The X-ray exposure associated to CBCT has been the subject of several studies performed on phantoms, animals, patients and the medical team [16–19]. The X-ray exposure may vary between manufacturers depending on parameters such as kVs, mAs, filter thickness and material, and number of projections. The estimated effective dose to the patient for one CBCT scan of the abdomen is approximately 3–10 mSv, generally lower than the comparable dose in an abdominal MDCT scan (10–12 mSv) [16, 20]. As for all interventional procedures using X-ray exposure, the operators should wear protective devices and leave the examination room when performing 3D scans, and CBCT acquisition should be used judiciously.

Therapy planning and navigation software

The availability of volumetric datasets showing tumor location, vascular territory and parenchymal environment at the time of the procedure provides an excellent platform to define a safe and effective route to the lesion and guide device positioning. The volumetric data are also amenable to multimodality or multi-phase fusion. Therapy planning software for both intra-arterial (chemo/radio) embolization and percutaneous ablation is commercially available and fully integrated with C-arm systems. Intraarterial therapy planning software (EmboGuide, Philips Healthcare or Flight Plan for Liver, GE Healthcare) is capable to automatically identify the feeding arteries to the targeted lesion(s). The basic workflow involves the 3D segmentation of the targeted lesion(s) on the CBCT dataset and the automatic extraction of candidate feeders from a starting point (normally the micro-catheter tip) to the targets. The use of a delayed parenchymal CBCT is often recommended for optimal tumor boundary delineation [21]. Needle planning software (XperGuide Ablation, Philips Healthcare or Innova TrackVision, GE Healthcare or iGuide, Siemens Healthcare) provides a simple technique to define the needle trajectory from the skin entry point to the target. The needle paths can be drawn in any direction and multiple paths can be concurrently shown [22].

CBCT datasets are acquired in a calibrated space where the position of the acquired 3D dataset is known with respect to the X-ray beam generation and the mechanical movements of both C-arm and angiographic table. This allows super-imposing the live fluoroscopy stream on a 3D rendering of the CBCT dataset including the graphics from the therapy plan. The 3D dataset and the needle or feeding vessel paths follow the rotation and angulation movements of the C-arm, translations of the table, and automatically adjusts to magnification changes. The operator can then follow the graphical overlays for device manipulation and/ or automatically move the C-arm into pre-defined positions that facilitate catheterization or accurate needle alignment towards the targeted lesion(s).

Clinical applications

CBCT and embolotherapy

Transarterial chemoembolization

The use of CBCT in the visualization and localization of hepatic lesions at the time of intervention is crucial for effective intra-arterial therapy in seeing and reaching the lesion and in assessing response [21]. DSA can provide excellent vascular visualization but it has less sensitivity for tumor detection than CT or CBCT due to its low softtissue contrast and 2D projection nature [15, 23-28]. This can also limit the identification of feeding vessels to tumor [29-31]. CBCT with its 3D nature, soft-tissue contrast, and especially coupled with post-processing software is superior to DSA in lesion detection and tumor feeding vessel identification [23, 30-37]. Figure 3 shows multimodality matching of a target HCC lesion in the pre-TACE MR with post-DEB delivery CBCT, confirming delivery of the DEB-contrast medium mixture. The intra-procedural DSA shows only a blush of the lesion. The role of CBCT can also be seen in therapy response assessment, in particular for Lipiodol deposition (Fig. 4) [27, 38–41] or for marginal contrast retention with DEB, which is associated with successful treatment outcomes 1 month post-DEB [27].

A more recent development is the Dual Phase CBCT, where a bi-phasic CBCT is acquired using a single contrast injection. Dual phase has increased tumor detection versus single-phase CBCT alone and is comparable to the gold standard of contrast-enhanced MDCT and MRI in lesion detection and in predicting therapy response [28, 42, 43]. With these highlights of CBCT in lesion detection, tumor feeding vessel identification, and therapy assessment, the addition of CBCT along with DSA can prolong patient survival [44].

Selective internal radiation therapy

Selective internal radiation therapy (SIRT) is a relatively new, catheter-directed treatment modality of both primary [45] and secondary [46, 47] liver tumors. In contrast to transarterial chemoembolization (TACE), an angiographic work-up is required prior to yttrium-90 (Y-90) loaded microsphere infusion into the hepatic artery [48]. Angiographic work-up mainly consists in identifying (and, if indicated, coil-embolizing) hepatoenteric arteries, originating from the hepatic arteries [49]; defining the vascular territory of all targeted hepatic arteries; and identifying the tumoral lesions within these vascular territories. Additionally, total volume calculation of the hepatic vascular territory and targeted liver tumors is important to correctly

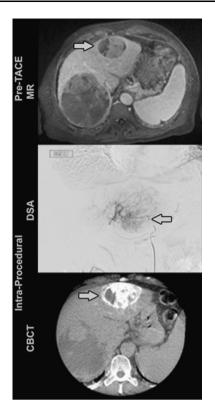

Fig. 3 74-year-old male with HCC based on imaging findings and elevated AFP level. NASH and cirrhosis etiology. Child-Pugh class B, BCLC B, ECOG 0. The *arrow* indicates the target lesion that was treated with DEBs. Note the matching of the lesion in the pre-TACE MR with the intra-procedural CBCT post-DEB delivery

calculate the total dose of yttrium-90 microspheres to be injected in the targeted hepatic arteries (Fig. 5), as well as fraction shunted to lung.

Digital subtraction angiography (DSA) is the gold standard to identify hepatoenteric arteries. However, Louie et al. [50] demonstrated that CBCT identified extrahepatic contrast enhancement in 52 % of cases. In 33 % of cases these additional CBCT observations, not demonstrated by DSA, lead to additional coil embolization and/or change in catheter position. Finally, in 19 % of cases, extrahepatic enhancement was, even in retrospect, not detected by Tc99-MAA imaging.

Total liver, lobar, and tumor volume measurements are typically performed based on conventional CT or MRI. However, parts of tumoral mass lesions located in the right or left liver lobe might be vascularized by the contralateral hepatic artery, which, potentially, might lead to miscalculation of the liver and tumor volume and finally might result in over- or undertreatment of one or both liver lobes resulting in suboptimal clinical outcome (Fig. 6). CBCT depicts perfused tissue location, which is essential for correct segment classification or pre-treatment portal vein embolization.

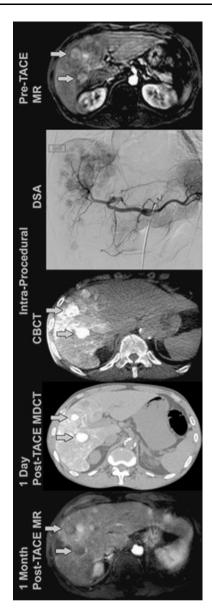

Fig. 4 55-year-old male patient with biopsy proven HCC. Hepatitis C and cirrhosis etiology. Child-Pugh class A, BCLC B, ECOG 0. The *arrows* indicate the lesions targeted with delivery of Lipiodol. Note that the lesion depiction on the pre- and intra-procedural imaging matches with the post-TACE imaging, and especially with the hypoenhancement 1 month post-TA

Renal embolization

Arterial embolization indications in oncologic kidney therapy are uncommon with the success of partial nephrectomy and percutaneous ablation. The main indications are embolization of hypervascular cancers and associated renal vein thrombosis to limit blood loss during renal cell carcinoma (RCC) surgery [51], or to primarily treat or prevent hemorrhage risk for angiomyolipoma (AML) [52].

AML is a common benign renal tumor. The major risk of AML is retroperitoneal hemorrhage by spontaneous

rupture of intratumoral aneurysms. Treatment is recommended when tumor size exceeds 4 cm, when aneurysms, symptoms, or hemorrhage history is present [53, 54]. The first line of treatment is angiographic embolization that needs to be selective and nephron-sparing. Identification of feeder vessels is required and can be optimized using CBCT with catheter injection from the renal artery and dedicated automatic vessel detection software. Automatic vessel detection software has shown efficiency during TACE [30–32] and can also facilitate AML embolization since specific tissue geographies supplied by specific vessels can be exquisitely mapped out (Figs. 7, 8, 9).

Prostate embolization

Prostate arterial embolization (PAE) is an emerging arterial embolization technique for the treatment of benign prostate hyperplasia [55–57] and could become an experimental alternative option to surgery, especially for patients who refuse surgery. Left and right prostatic arteries (PA) are embolized when possible during the same procedure. CBCT has shown potential utility in this procedure to avoid untargeted vessel embolization (inferior vesical artery or rectal artery with subsequent collateral off-target damage) and to optimize catheter placement and selective embolization [58].

The role of dual-phase CBCT with automatic vessel detection software (EmboGuide, Philips Healthcare) during PAE may define vessels and perfused tissue territory. Dual-Phase CBCT can be acquired using the following protocol: 24 cc of iodine contrast at 2 cc/s, delay 4 s, considering a single CBCT scan duration of 8 s. The arterial phase CBCT is acquired with a 4 s delay after contrast injection, while the delayed phase CBCT is obtained 5 s after the end of the first CBCT scan. Figure 10 shows well-visible prostatic enhancement, especially on the delayed phase, enabling 3D prostate segmentation for software-assisted detection of its arterial supply (Fig. 11). Software-assisted detection of prostatic vessels is feasible and collateral non-target vessels may also be successfully depicted on CBCT.

CBCT and tumor ablation

Image-guided percutaneous ablation is a minimally invasive, therapeutic option for localized disease. Recurrence and survival rates depend on complete ablation of the entire tumor including a sufficient margin of surrounding healthy tissue [59].

CBCT may provide a guidance method for ablation procedures and enables ablation procedures requiring CT guidance to be performed in the interventional fluoroscopy/ angiography suite, without requiring a CT and without impacting workflow, especially in facilities without a dedicated IR CT [60].

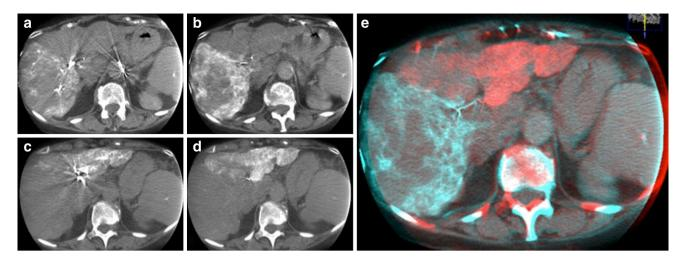

Fig. 5 a–e Diffuse metastatic tumoral involvement of both liver lobes in a 67-year-old woman presenting with chemorefractory liver metastases from breast carcinoma. Angiographic work-up prior to Y90-radioembolization included CBCT imaging demonstrating the

vascular territory of right and left liver lobe. The vascular territory of both hepatic arteries does not fully agree with the morphological division into the right and left liver lobe

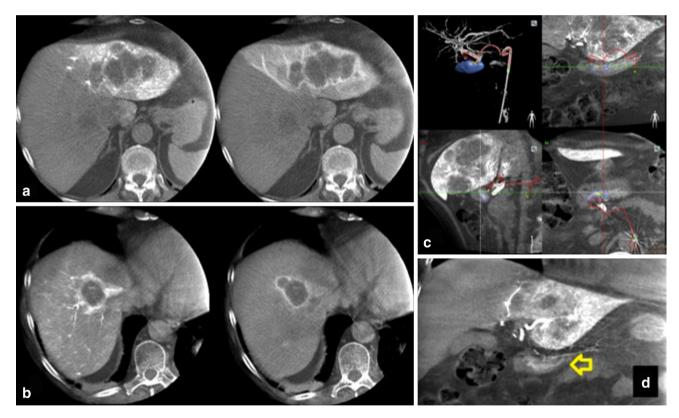

Fig. 6 a–d CBCT imaging during Y90 work-up in a 60-year-old patient suffering from chemorefractory colorectal liver metastases clearly shows a small hepatoenteric vessel, feeding the gastric wall:

As with embolotherapy, CBCT can assist in all steps of thermal ablation (planning, positioning needles, ablation monitoring, modification of needle plan, post-ablation assessment and verification of completion) for both thoracic and abdominal tumors. For thoracic tumors, right gastric artery. Using Emboguide, the small hepatoenteric vessel was identified on angiography. Subsequently, proximal coil embolization of the right gastric artery was performed

respiratory gating may minimize motion mis-registration, thus facilitating navigation.

Indeed, once the patient is positioned on the angiographic table, a pre-procedural CBCT is performed to visualize the target lesion and plan the procedure.

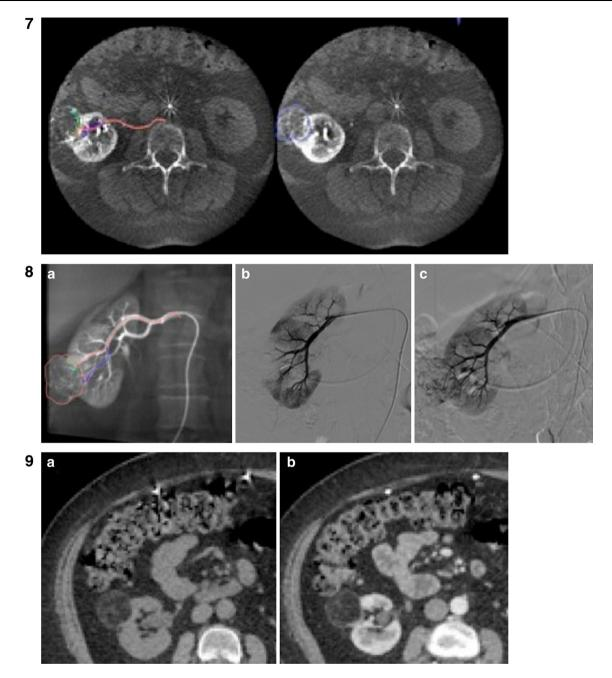

Figs. 7–9 Angiomyolipoma embolization. AML was segmented on enhanced CBCT (7). Emboguide software automatically detected feeder vessels (8a). Embolization was performed in those vessels (8b). At the end of the procedure, 2D angiography showed

devascularization of the lesion (8c). CT 1 month after procedure showed complete devascularization of the tumor (unenhanced CT 9a and enhanced CT 9b)

The operator can segment the lesion and determine the skin entry point as well as the target. Information for procedure planning including ablation device path, depth and required number of probes can be obtained (Fig. 12). Some software versions also allow overlay of the manufacturer-specified ablation area superimposed on the segmented lesion, to assist in determining the number and location of subsequent ablation probes needed to obtain a

safe ablation zone and a complete coverage of lesion. (Fig. 13) The ablation isotherms can interact with 3D lesion segmentation, multimodality-defined tumor, and user-defined safety margins (when available) to identify potential areas of undertreatment (or "tumor at risk for undertreatment").

Once the planning is completed, the probes are advanced under guidance of the co-registered CBCT and

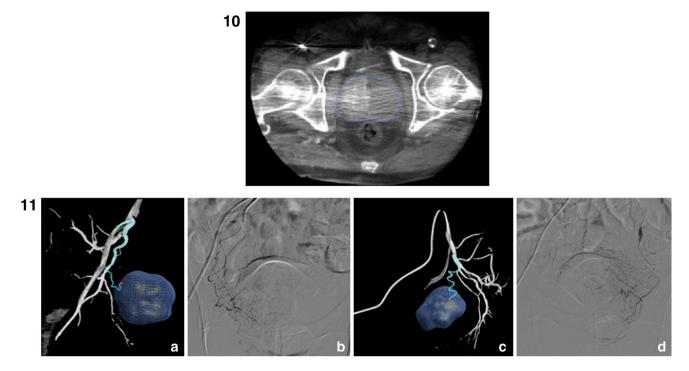

Figs. 10–11 Prostate Embolization. Prostate enhancement on delayed phase where segmentation was performed (10). Emboguide software detected one right prostatic artery and one left PA (11a, c) which were seen on 2D arteriography (11b, d)

fluoroscopy. A CBCT is repeated to confirm correct probe positioning, (Fig. 14) or to adjust the plan based upon actual needle location.

Once the ablation is complete, repeat CBCT is performed to rule out peri-procedural complications such as a pneumothorax following a lung ablation (Fig. 15) and to assess the adequacy of the ablation zone. Previous literature concerning CBCT-guided lung and bone biopsies demonstrated that unenhanced pre-procedural CBCT is sufficient to delineate the lesion and enable segmentation [22, 61]. The same could be applied in ablation cases [62]; for difficult lung ablations close to vital structures, a contrast enhancement CBCT may be needed.

Most abdominal ablations will also require a contrastenhanced CBCT pre-procedurally and post-procedurally. Several techniques are possible for contrast injection during CBCT scan.

In a preliminary study, Morimoto et al. [63] suggested the use of intra-arterial contrast-enhanced CBCT to optimize liver lesion conspicuity for ablation and to monitor therapy. All five patients were successfully treated at 1 month; however, this requires catheterization of the hepatic artery. Peripheral intravenous injection is an alternative option which is the method used by the authors during the pre-procedural CBCT (data unpublished) to provide an optimal visualization of lesion target (both hepatic and renal tumors) and adjacent structures, used for ablation planning.

Moreover, in a preliminary series including 12 hepatic lesions treated with RFA, Iwzawa et al. [64] concluded the efficacy of intravenous contrast-enhanced C-arm CT for assessing ablative areas and safety margins immediately after treatment is nearly equivalent to that of MDCT performed 3–7 day after RFA.

Contrast-enhanced CBCT can be avoided in cases of contrast allergy or renal failure. Fusion of MRI or PET to the CBCT may be helpful to define tumor or vessels in these cases. As described by Abi-Jaoudeh et al. [65], previous diagnostic imaging such as contrast-enhanced CT, PET-CT or MRI can be co-registered with unenhanced pre-procedural CBCT to plan the procedure and with the post-procedural CBCT to assess the completion of the ablation.

C-arm CBCT intrinsically has also potential disadvantages in terms of contrast resolution, image quality and FOV. However, the use of co-registration/fusion with diagnostic imaging or enhanced or other phaseenhanced CBCT may overcome some of these limitations [66].

In addition, the image quality can also be affected by motion artifacts; thus, patient setup and support staff training are vital to improve image quality [67].

Figs. 12–15 65-year-old male, Colon rectal cancer lung metastasis: MWA ablation. Fig. 12 Pre-procedural CBCT: lesion visualization (12a) with Lesion Segmentation (orange line) (12b) and adding 5 mm safe margins (blue line lesion; orange line safe margins) (12c). Fig. 13 Ablation planning: MW virtual probe with predicted ablation area (manufacturer specific) overlaying to segmented lesion with 5 mm safe margins covered in axial (13a) and progression view visualization (13b). Fig. 14 Intra-procedural CBCT: wrong MW probe placement (14a, **b**) with upper zone of lesion uncovered by the predictable ablation area (14b); and subsequent repositioning with all lesion with 5 mm safe margins covered by the predictable ablation area. Fig. 15 Post-procedural CBCT, any complication demonstrated

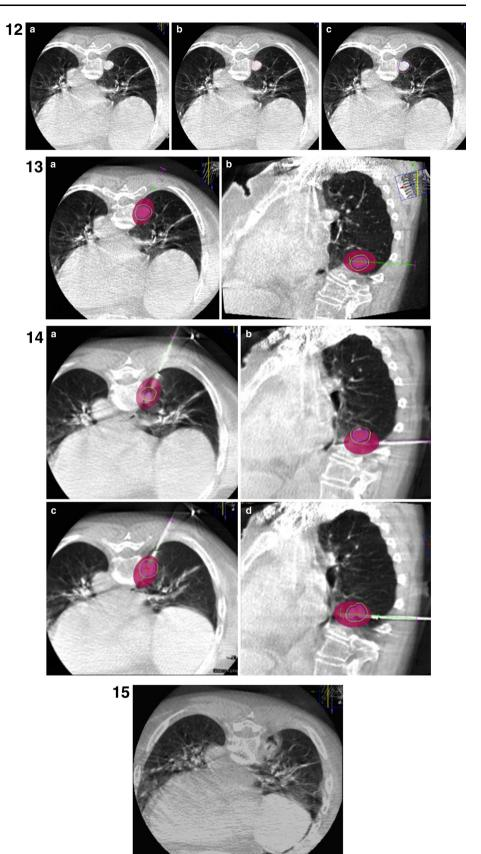

Conclusion

CBCT imaging is a new and empowering imaging technology to add to the arsenal of the interventional radiologist/interventional oncologist. Given the current body of evidence for transarterial chemoembolization and promising future applications such as radioembolization and prostatic arterial embolization, CBCT is expected to become a mainstay imaging modality in tumor embolotherapy. Initial results on percutaneous tumor ablation are promising but more evidence is required to establish its role for different clinical applications. Multimodality navigation, semi-automatic fusion, semi-automatic vessel detection, dual-phase CBCT, ablation planning, and synergy with ultrasound are early and emerging options, whose added values and potential advantages are in the process of being defined.

Certainly, CBCT is one of the most interesting and empowering IR/IO tools to emerge in recent times.

Acknowledgments This study supported in part by the Intramural Research Program of the NIH and the NIH Center for Interventional Oncology (BJW & NAJ). NIH and Philips Healthcare have a cooperative research and development agreement.

Conflict of interest The authors declare no conflict of interest.

References

- 1. Solomon SB, Silverman SG (2010) Imaging in interventional oncology. Radiology 257(3):624–640
- Abi-Jaoudeh N, Duffy AG, Greten TF, Kohn EC, Clark TW, Wood BJ (2013) Personalized oncology in interventional radiology. J Vasc Interv Radiol 24(8):1083–1092
- Chen X, Xiao E, Shu D, Yang C, Liang B, He Z, Bian D (2014) Evaluating the therapeutic effect of hepatocellular carcinoma treated with transcatheter arterial chemoembolization by magnetic resonance perfusion imaging. Eur J Gastroenterol Hepatol 26(1):109–113
- 4. Kim I, Kim DJ, Kim KA, Yoon SW, Lee JT (2014) Feasibility of MDCT angiography for determination of tumor-feeding vessels in chemoembolization of hepatocellular carcinoma. J Comput Assist Tomogr. [Epub ahead of print]
- Buckner CA, Venkatesan A, Locklin JK, Wood BJ (2011) Realtime sonography with electromagnetic tracking navigation for biopsy of a hepatic neoplasm seen only on arterial phase computed tomography. J Ultrasound Med 30(2):253–256
- Park BJ, Byun JH, Jin YH, Won HJ, Shin YM, Kim KW, Park SJ, Kim PN (2009) CT-guided radiofrequency ablation for hepatocellular carcinomas that were undetectable at US: therapeutic effectiveness and safety. J Vasc Interv Radiol 20(4):490–499
- Ryan R, Sofocleous C, Schöder H et al (2013) Split-dose technique for FDG PET/CT-guided percutaneous ablation: a method to facilitate lesion targeting and to provide immediate assessment of treatment effectiveness. Radiology. doi:10.1148/radiol.13121462
- Tuncali K, Morrison PR, Winalski CS, Carrino JA, Shankar S, Ready JE, vanSonnenberg E, Silverman SG (2007) MRI-guided percutaneous cryotherapy for soft-tissue and bone metastases: initial experience. Am J Roentgenol 189(1):232–239

- Grass M, Guillemaud R, Rasche V (2009) Interventional X-ray volume tomography. In: Grangeat P (ed) Tomography. Wiley, New York, pp 287–306
- Racadio JM, Babic D, Homan R et al (2007) Live 3D guidance in the interventional radiology suite. Am J Roentgenol 189(6):W357–W364
- Grass M, Koppe R, Klotz E et al (1999) Three-dimensional reconstruction of high contrast objects using C-arm image intensifier projection data. Comput Med Imaging Graph 23(6):311–321
- Lin M, Loffroy R, Noordhoek N et al (2011) Evaluating tumors in transcatheter arterial chemoembolization (TACE) using dualphase cone-beam CT. Minim Invasive Ther Allied Technol 20(5):276–281
- Caroff J, Jittapiromsak P, Ruijters D et al (2014) Use of time attenuation curves to determine steady-state characteristics before C-arm CT measurement of cerebral blood volume. Neuroradiology 56(3):245–249
- Tognolini A, Louie J, Hwang G et al (2010) C-arm computed tomography for hepatic interventions: a practical guide. J Vasc Interv Radiol 21(12):1817–1823
- 16. Kothary N, Abdelmaksoud MH, Tognolini A et al (2011) Imaging guidance with C-arm CT: prospective evaluation of its impact on patient radiation exposure during transhepatic arterial chemoembolization. J Vasc Interv Radiol 22(11):1535–1543
- 17. Schulz B, Heidenreich R, Heidenreich M et al (2012) Radiation exposure to operating staff during rotational flat-panel angiography and C-arm cone beam computed tomography (CT) applications. Eur J Radiol 81(12):4138–4142
- Suzuki S, Yamaguchi I, Kidouchi T, Yamamoto A, Masumoto T, Ozaki Y (2011) Evaluation of effective dose during abdominal three-dimensional imaging for three flat-panel-detector angiography systems. Cardiovasc Intervent Radiol 34(2):376–382
- Paul J, Jacobi V, Farhang M, Bazrafshan B et al (2013) Radiation dose and image quality of X-ray volume imaging systems: conebeam computed tomography, digital subtraction angiography and digital fluoroscopy. Eur Radiol 23(6):1582–1593
- 20. Braak SJ, van Strijen MJ, van Es HW, Nievelstein RA, van Heesewijk JP (2011) Effective dose during needle interventions: cone-beam CT guidance compared with conventional CT guidance. J Vasc Interv Radiol 22(4):455–461
- 21. Tacher V, Radaelli A, Lin M et al (2014) How i do it: cone beam computed tomography during transarterial chemoembolization for liver cancer. Radiology. Accepted
- 22. Floridi C, Muollo A, Fontana F et al (2014) C-arm cone-beam computed tomography needle path overlay for percutaneous biopsy of pulmonary nodules, Radiol med. [Epub ahead of print]
- 23. Wallace MJ, Murthy R, Kamat PP et al (2007) Impact of C-arm CT on hepatic arterial interventions for hepatic malignancies. J Vasc Interv Radiol 18(12):1500–1507
- Wallace MJ, Kuo MDK, Glaiberman C et al (2008) Threedimensional C-arm cone-beam CT:applications in the interventional suite. J Vasc Interv Radiol 19:799–813
- Wallace MJ (2007) C-arm computed tomography for guiding hepatic vascular interventions. Tech Vasc Interv Radiol 10(1):79–86
- 26. Hirota S, Nakao N, Yamamoto S et al (2006) Cone-beam CT with flat-panel-detector digital angiography system: early experience in abdominal interventional procedures. Cardiovasc Intervent Radiol 29(6):1034–1038
- 27. Suk OhJ, Jong Chun H et al (2013) Transarterial chemoembolization with drug-eluting beads in hepatocellular carcinoma:

usefulness of contrast saturation features on cone-beam computed tomography imaging for predicting short-term tumor response. J Vasc Interv Radiol 24(4):483–489

- Miyayama S, Yamashiro M, Okuda M et al (2011) Detection of corona enhancement of hypervascular hepatocellular carcinoma by C-arm dual-phase cone-beam CT during hepatic arteriography. Cardiovasc Intervent Radiol 34(1):81–86
- 29. Meyer B, Witschel M, Frericks B et al (2009) The value of combined soft-tissue and vessel visualisation before transarterial chemoembolisation of the liver using C-arm computed tomography. Eur Radiol 19(9):2302–2309
- 30. Deschamps F, Solomon S, Thornton R et al (2010) Computed analysis of three-dimensional cone-beam computed tomography angiography for determination of tumor-feeding vessels during chemoembolization of liver tumor: a pilot study. Cardiovasc Intervent Radiol. [Epub ahead of print]
- 31. Miyayama S, Yamashiro M, Okuda et al (2009) Usefulness of cone-beam computed tomography during ultraselective transcatheter arterial chemoembolization for small hepatocellular carcinomas that cannot be demonstrated on angiography. CardioVasc Intervent Radiol 32(2):255–264
- Iwazawa J, Ohue S, Hashimoto N et al (2013) Clinical utility and limitations of tumor-feeder detection software for liver cancer embolization. Eur J Radiol 82(10):1665–1671
- 33. Tacher V, Lin M, Bhagat N et al (2013) Dual-phase cone-beam computed tomography to see, reach, and treat hepatocellular carcinoma during drug-eluting beads transarterial chemo-embolization. J Vis Exp 2(82):50795
- 34. Higashihara H, Osuga K, Onishi H et al (2012) Diagnostic accuracy of C-arm CT during selective transcatheter angiography for hepatocellular carcinoma: comparison with intravenous contrastenhanced, biphasic, dynamic MDCT. Eur Radiol 22(4):872–879
- 35. Yu MH, Kim JH, Yoon J-H et al (2013) Role of C-arm CT for transcatheter arterial chemoembolization of hepatocellular carcinoma: diagnostic performance and predictive value for therapeutic response compared with gadoxetic acid-enhanced MRI. Am J Roentgenol 201(3):675–683
- 36. Miyayama S, Matsui O, Yamashiro M et al (2009) Detection of hepatocellular carcinoma by CT during arterial portography using a cone-beam CT technology: comparison with conventional CTAP. Abdom Imaging 34:502–506
- Iwazawa J, Ohue S, Hashimoto N et al (2010) Detection of hepatocellular carcinoma: comparison of angiographic C-arm CT and MDCT. Am J Roentgenol 195(4):882–887
- Wang Z, Lin M, Lesage D et al (2014) Three-dimensional evaluation of lipiodol retention in HCC after chemoembolization: a quantitative comparison between CBCT and MDCT. Acad Radiol 21(3):393–399
- 39. Chen R, Geschwind J-F, Wang Z et al (2013) Quantitative assessment of lipiodol deposition after chemoembolization: comparison between cone-beam CT and multi-detector CT. J Vasc Interv Radiol 24(12):1837–1844
- Jeon UB, Lee JW, Choo KS et al (2009) Iodized oil uptake assessment with cone-beam CT in chemoembolization of small hepatocellular carcinomas. World J Gastroenterol 15(46):5833–5837
- Iwazawa J, Ohue S, Kitayama T et al (2011) C-arm CT for assessing initial failure of iodized oil accumulation in chemoembolization of hepatocellular carcinoma. Am J Roentgenol 197(2):W337–W342
- 42. Loffroy R, Lin M, Yenokyan G et al (2013) Intraprocedural C-arm dual-phase cone-beam CT: can it be used to predict short-term response to TACE with drug-eluting beads in patients with hepatocellular carcinoma? Radiology 266(2):636–648
- 43. Loffroy R, Lin M, Rao P et al (2012) Comparing the detectability of hepatocellular carcinoma by C-arm dual-phase cone-beam computed tomography during hepatic arteriography with

conventional contrast-enhanced magnetic resonance imaging. Cardiovasc Intervent Radiol 35(1):97–104

- 44. Iwazawa J, Ohue S, Hashimoto N et al (2012) Survival after C-arm CT-assisted chemoembolization of unresectable hepatocellular carcinoma. Eur J Radiol 81(12):3985–3992
- 45. Sato K, Lewandowski R, Mulcahy M et al (2008) Unrespectable chemo refractory liver metastases: radioembolization with 90Y microspheres: safety, efficacy and survival. Radiology 247:507–515
- 46. Salem R, Lewandowski R, Mulcahy M et al (2010) Radioembolization for hepatocellular carcinoma using Yttrium-90 microspheres: a comprehensive report of long-term outcomes. Gastroenterology 138:52–64
- 47. Hendlisz A, Van den Eynde M, Peeters M et al (2010) Phase III trial comparing protracted intravenous fluorouracil infusion alone or with yttrium-90 resin microspheres radioembolization for liver-limited metastatic colorectal cancer refractory to standard chemotherapy. J Clin Oncol 28:3687–3694
- Maleux G, Heye S, Vaninbroukx J et al (2010) Angiographic considerations in patients undergoing liver-directed radioembolization with 90Y microspheres. Acta Gastroenterol Belg 73:489–496
- Heusner T, Hamami M, Ertle J et al (2010) Angiography-based C-arm CT for the assessment of extrahepatic shunting before radioembolization. Rofo 182:603–608
- Louie J, Kothary N, Kuo W et al (2009) Incorporating cone-beam CT into the treatment planning for Yttrium-90 radioembolization. J Vasc Intervent Radiol 20:606–613
- Bakal CW, Cynamon J, Lakritz PS, Sprayregen S (1993) Value of preoperative renal artery embolization in reducing blood transfusion requirements during nephrectomy for renal cell carcinoma. J Vasc Interv Radiol 4(6):727–731
- Ramon J, Rimon U, Garniek A et al (2009) Renal angiomyolipoma: long-term results following selective arterial embolization. Eur Urol 55(5):1155–1161
- Chan CK, Yu S, Yip S, Lee P (2011) The efficacy, safety and durability of selective renal arterial embolization in treating symptomatic and asymptomatic renal angiomyolipoma. Urology 77(3):642–648
- 54. Chatziioannou A, Gargas D, Malagari K et al (2012) Transcatheter arterial embolization as therapy of renal angiomyolipomas: the evolution in 15 years of experience. Eur J Radiol 81(9):2308–2312
- 55. Gao YA, Huang Y, Zhang R et al (2014) Benign prostatic hyperplasia: prostatic arterial embolization versus transurethral resection of the prostate—a prospective, randomized, and controlled clinical trial. Radiology 270(3):920–928
- 56. Pisco J, Campos Pinheiro L, Bilhim T et al (2013) Prostatic arterial embolization for benign prostatic hyperplasia: short- and intermediate-term results. Radiology 266(2):668–677
- 57. Bilhim T, Pisco J, Rio Tinto H et al (2013) Unilateral versus bilateral prostatic arterial embolization for lower urinary tract symptoms in patients with prostate enlargement. Cardiovasc Intervent Radiol 36(2):403–411
- Bagla S, Rholl KS, Sterling KM et al (2013) Utility of cone-beam CT imaging in prostatic artery embolization. J Vasc Interv Radiol 24(11):1603–1607
- 59. Widmann G, Bodner G, Bale R et al (2009) Tumour ablation: technical aspects. Cancer Imaging 9:S63–S67
- Carrafiello G, Mangini M, De Bernardi I et al (2010) Microwave ablation therapy for treating primary and secondary lung tumours: technical note. Radiol Med 115:962–974
- Carrafiello G, Fontana F, Mangini M et al (2012) Initial experience with percutaneous biopsies of bone lesions using XperGuide cone-beam CT (CBCT): technical note. Radiol Med 117(8):1386–1397

- 62. Busser WM, Braak SJ, Fütterer JJ et al (2013) Cone beam CT guidance provides superior accuracy for complex needle paths compared with CT guidance. Br J Radiol 86(1030):310–318
- Morimoto M, Numata K, Kondo M et al (2010) C-arm cone beam CT for hepatic tumor ablation under real-time 3D imaging. Am J Roentgenol 194(5):W452–W454
- 64. Iwazawa J, Ohue S, Hashimoto N et al (2012) Ablation margin assessment of liver tumors with intravenous contrast-enhanced C-arm computed tomography. World J Radiol 4(3):109–114
- 65. Abi-Jaoudeh N, Mielekamp P, Noordhoek N et al (2012) Conebeam computed tomography fusion and navigation for real-time

positron emission tomography-guided biopsies and ablations: a feasibility study. J Vasc Interv Radiol 23(6):737-743

- 66. Abi-Jaoudeh N, Kruecker J, Kadoury S et al (2012) Multimodality image fusion-guided procedures: technique, accuracy, and applications. Cardiovasc Intervent Radiol 35(5):986–998
- Abi-Jaoudeh N, Kobeiter H, Xu S, Wood BJ (2013) Image fusion during vascular and nonvascular image-guided procedures. Tech Vasc Interv Radiol 16(3):168–176