


RESEARCH

Open Access



Subclinical microvascular changes in ANCA-vasculitides: the role of optical coherence tomography angiography and nailfold capillaroscopy in the detection of disease-related damage

P Triggianese^{1*} , A D'Antonio¹, C Nesi², B Kroegler¹, M Di Marino², P Conigliaro¹, S Modica¹, E Greco¹, C Nucci², A Bergamini¹, MS Chimenti¹ and M Cesareo²

Abstract

Background Both cardiovascular and complement-mediated disorders might lead to microvascular damages in anti-neutrophil cytoplasm autoantibodies (ANCA)-associated vasculitides (AAV). We aimed at investigating, for the first time, subclinical microvascular abnormalities with non-invasive techniques in AAV patients by analyzing both retinal and nailfold capillary changes. Retinal plexi were investigated using optical coherence tomography angiography (OCT-A), while nailfold capillary changes by video-capillaroscopy (NVC). Potential correlations between microvessels' abnormalities and disease damage were also explored.

Methods An observational study was conducted on consecutive patients who met the inclusion criteria of defined diagnosis of eosinophilic granulomatosis with polyangiitis (EGPA), granulomatosis with polyangiitis (GPA), and microscopic polyangiitis (MPA), age $\geq 18 \leq 75$ yrs, and no ophthalmological disorders. Disease activity was assessed by Birmingham Vasculitis Activity Score (BVAS), damage by Vasculitis Damage Index (VDI), and poorer prognosis by the Five Factor Score (FFS). Quantitative analysis of vessel density (VD) was performed by OCT-A in both superficial and deep capillary plexi. Figures and detailed analysis from NVC were performed for all subjects in the study.

Results Included AAV patients ($n=23$) were compared with 20 age/sex-matched healthy controls (HC). Retinal VD in superficial whole and parafoveal plexi resulted significantly decreased in AAV compared to HC ($P=0.02$ and $P=0.01$, respectively). Furthermore, deep whole and parafoveal vessel density was strongly reduced in AAV than HC ($P \leq 0.0001$ for both). In AAV patients, significant inverse correlations occurred between VDI and OCTA-VD in both superficial (parafoveal, $P=0.03$) and deep plexi (whole, $P=0.003$, and parafoveal $P=0.02$). Non-specific NVC pattern abnormalities occurred in 82% of AAV patients with a similar prevalence (75%) in HC. In AAV, common abnormalities were edema

*Correspondence:

P Triggianese
triggianese@med.uniroma2.it

Full list of author information is available at the end of the article



© The Author(s) 2023. **Open Access** This article is licensed under a Creative Commons Attribution 4.0 International License, which permits use, sharing, adaptation, distribution and reproduction in any medium or format, as long as you give appropriate credit to the original author(s) and the source, provide a link to the Creative Commons licence, and indicate if changes were made. The images or other third party material in this article are included in the article's Creative Commons licence, unless indicated otherwise in a credit line to the material. If material is not included in the article's Creative Commons licence and your intended use is not permitted by statutory regulation or exceeds the permitted use, you will need to obtain permission directly from the copyright holder. To view a copy of this licence, visit <http://creativecommons.org/licenses/by/4.0/>. The Creative Commons Public Domain Dedication waiver (<http://creativecommons.org/publicdomain/zero/1.0/>) applies to the data made available in this article, unless otherwise stated in a credit line to the data.

and tortuosity in a comparable distribution with HC. Correlations between NVC changes and OCT-A abnormalities have not been described.

Conclusion Subclinical microvascular retinal changes occur in patients with AAV and correlate with the disease-related damage. In this context, the OCT-A can represent a useful tool in the early detection of vascular damage. AAV patients present microvascular abnormalities at NVC, whose clinical relevance requires further studies.

Keywords Anti-neutrophil cytoplasm autoantibodies, Damage, Optical coherence tomography angiography, Retina, Vasculitides

Background

Anti-neutrophil cytoplasm autoantibodies (ANCA)-associated vasculitides (AAV) are rare diseases characterized by a blood vessel inflammation resulting in organ dysfunctions [1–3]. Granulomatosis with polyangiitis (GPA), previously known as Wegener's granulomatosis, is the most common AAV and it is characterized by granulomatous and necrotizing inflammation that usually involves the upper and lower respiratory tract, and necrotizing vasculitis of small to medium vessels [4]. Also, the Eosinophilic Granulomatosis with Polyangiitis (EGPA) - formerly known as Churg-Strauss Syndrome (CSS) - is characterized by granulomatous and necrotizing vasculitis affecting small-to-medium sized vessels, but it is peculiarly typified by an eosinophil rich inflammation associated with severe bronchial asthma, and hyper eosinophilia [5]. Microscopic polyangiitis (MPA) is the small vessels necrotizing vasculitis without both the granulomatous inflammation and the relevant immune deposits [6]. A third of AAV patients shows ANCA, mainly p-ANCA that recognize, in 80–90% of cases, the myeloperoxidase (MPO-ANCA) with a perinuclear/nuclear staining using indirect immunofluorescence on ethanol-fixed neutrophils; p-ANCA are preferentially associated with MPA [4–6]. However, c-ANCA are mainly associated with GPA and are directed against the proteinase 3 (PR3-ANCA) showing a diffuse cytoplasmic staining [7]. EGPA patients with MPO-ANCA have been reported to show a more “vasculitic phenotype,” with the respect to the ANCA negative patients who often present peripheral neuropathy, palpable purpura, glomerulonephritis and, rarely, alveolar hemorrhage [8]. EGPA is believed to have a better prognosis than other types of AAV [9] though cardiac involvement is an independent risk factor of mortality [10]. In AAV, Birmingham Vasculitis Activity Score (BVAS) is used to define patients' disease activity [11] while the damage can be evaluated by using the Vasculitis Damage Index (VDI), which is a comprehensive and validated clinical checklist that records the accumulation of damage from the disease onset [12]. An AAV prognosis measure is the Five Factor Score (FFS), which has significant prognostic value and correlates with the presence of five clinical presentations (renal impairment, proteinuria, and involvement of

the cardiovascular, gastrointestinal, and central nervous systems) [11]. Among the organs and systems potentially involved in AAV, the eye can be affected often in GPA, with changes in orbital tissues, conjunctiva, eyelids, and cornea [13, 14]. Posterior segment is less commonly involved in AAV, and abnormalities in retinal vessels and/or choroidal circulation have been rarely documented [14, 15]. Only few case reports documented occlusive vasculitides in retinal network, particularly in ANCA negative AAV patients [16–28].

The prevalence of microvascular retinal changes, particularly in a pre-symptomatic phase, has not been thoroughly investigated in AAV patients. Furthermore, a routine screening of retinal abnormalities is not recommended for individuals with AAV excepted for the detection of possible toxic damages related to treatments [15].

Evidence from the literature supports the role of the optical coherence tomography angiography (OCT-A) as a non-invasive diagnostic tool for the early detection of subclinical retinopathy in systemic autoimmune diseases [29]. Accordingly, we recently documented, for the first time, subclinical abnormalities in retinal microvascular network in patients with Systemic Lupus Erythematosus (SLE) by using OCT-A [30–33].

In recent years, an increasing focus has emerged on the usefulness of the non-invasive microvascular examination also at the nailfold bed in the context of several systemic diseases. Specifically, nail bed capillaroscopy is to evaluate patients with suspicion of systemic sclerosis (mainly), mixed connective tissue disease, and other autoimmune diseases [34]. It is also used in non-autoimmune disorders [35–38]. The nailfold capillary evaluation by using videocapillaroscopy (NVC) has been interestingly performed in patients with diabetes mellitus, arterial hypertension, and in subjects with ophthalmologic disorders such as glaucoma and chorioretinitis [35–37]. Furthermore, recent findings documented NVC-microangiopathic patterns in AAV patients, with a possible correlation with disease activity [38].

We aimed at exploring for the first time subclinical microvascular changes in AAV patients by both OCT-A at retinal level and NVC. Furthermore, potential correlations between microvascular findings and disease activity and damage have been analyzed.

Methods

A monocentric cross-sectional observational study, from 1 September 2020 to 31 October 2021, was conducted on patients with established AAV recruited from the tertiary care center of Rheumatology Unit, Tor Vergata University Hospital in Rome (Italy).

Inclusion criteria were: (1) a diagnosis of EGPA, GPA, and MPA [3, 39]; (2) age ≥ 18 and ≤ 75 years; (3) intraocular pressure (IOP) < 21 mmHg on diurnal testing with measurements using Goldmann applanation tonometry; (4) best-corrected visual acuity (BCVA) ≥ 0.5 logMAR; (5) spherical equivalent refractive error between -6.0 and $+4.0$ diopters [30–32]. Exclusion criteria were: (1) established primary ocular diseases including glaucoma; (2) systemic disorders with known retinal involvement such as diabetes, severe renal dysfunctions, and other autoimmune systemic diseases (current and past medical history); (3) neoplasia; (4) pregnancy or lactation; (5) systemic treatments affecting retinal function [30–32, 40].

Among 47 consecutive AAV patients referring to the Rheumatology Unit, during the considered time interval, 23 patients fulfilled inclusion criteria and were compared with 20 healthy controls (HC). Clinical data, therapies, and accumulated damage were registered.

Clinical records included age at the disease onset/diagnosis, disease duration, concomitant disorders, and therapies. From all the patients in the study, serum levels of complement components C3 and C4, determination of MPO/PR3-ANCA, total Immunoglobulin (Ig)E, anti-nuclear antibodies (ANA) titer, rheumatoid factor (RF) were obtained. Levels of C3 and C4 were measured using nephelometric assays (normal values 90–180 mg/dL and 10–40 mg/dL for C3 and C4, respectively), while PR3 and MPO were determined with Chemiluminescent Immunoassay (CLIA, normal values < 20 U for both). ANA detection was conducted using IFA performed with HEp-2 cells (negative at the 1:80 dilution). The quantitative measurement of IgE was obtained by immunoturbidimetric assay (normal values < 90 IU/ml). Serum levels of glucose, creatinine, and 24-h proteinuria were also added to the panel to confirm glycemic homeostasis and renal function: normal values were 70–99 mg/dL for glucose, 0.7–1.2 mg/dL for creatinine, and < 300 mg/24 h for 24-h proteinuria.

AAV disease activity was assessed by expert rheumatologists by using BVAS, damage by VDI, and poorer prognosis by the FFS, in accordance with a good clinical practice [11, 12, 41, 42].

Nailfold vessel examinations were performed at the Rheumatology Unit by expert rheumatologists by using the NVC (Inspectis Digital Capillaroscope Light CAP-1). The following morphological and dynamic parameters were evaluated: capillary distribution (homogeneous vs. nonhomogeneous distribution of capillaries arranged in

parallel to the distal row of the nail fold), capillary morphology (presence vs. absence of tortuous capillaries), capillary diameter (dilated capillaries, > 20 μm ; capillary ectasia, 30–50 μm ; megacapillaries, > 50 μm), capillary density (abnormal if number of capillary loops < 7 per linear mm), microhemorrhages (presence vs. absence), neoangiogenesis (presence vs. absence), edema (presence vs. absence), sub-papillary venous plexus (visible vs. non visible), flow (normal, granular, slow).

All subjects underwent ophthalmological evaluation at the Ophthalmology Unit of the Tor Vergata University Hospital in Rome (Italy). The best-corrected visual acuity (BCVA) was measured using a standard LogMAR eye chart according to the Early Treatment of Diabetic Retinopathy Study (ETDRS) protocol [43]. The IOP was measured by using Goldmann applanation tonometry [44–46]. Both eyes of each participant were examined with a 6×6 mm scanning protocol of the macula area using the Avanti Angiovue OCT-A (Optovue XR Avanti, Fremont, CA, USA). The vessel density (VD) was then calculated using the instrument's built-in software. VD of both the superficial and deep plexi of the whole image, foveal, and parafoveal zone was recorded; foveal avascular zone (FAZ) area has been measured [30, 31, 44–46]. Exclusion criteria for a poor image quality according to specific criteria including low-quality index (< 7), presence of blink artifacts, motion or doubling artifacts caused by poor fixation, and media opacities obscuring the view of the vasculature [44–46]. All OCT-A measurements were performed at the same time of the day in both patients and controls and by the same expert ophthalmologist. Measures of the retinal thickness, both the foveal (FT) and the parafoveal thickness (PFT), obtained by using OCT-scans, were also registered, for completeness [32].

The control group consisted of 20 HC who were age/sex and refractive index/BCVA matched with AAV patients. Both eyes of each control were evaluated.

The study described has been carried out in accordance with The Code of Ethics of the World Medical Association (Declaration of Helsinki) for experiments involving humans (updated 2008). Informed consent was obtained from all subjects and the study was approved by the scientific ethic committee of the Tor Vergata University Hospital in Rome (Italy).

Statistical analysis

D'Agostino and Pearson omnibus test was used to test the normality of data. Mean and standard deviation (SD) expressed normally distributed variables. Non-normally distributed variables were analyzed using median with percentile ranges. Categorical variables were presented with absolute frequencies and percentages. Continuous variables were compared using the parametric unpaired

T test or the nonparametric Mann-Whitney U test when appropriate. Categorical variables were compared using the Chi-squared test or Fisher's exact test when appropriate. The significance of any correlation was determined by Pearson's correlation test. P values < 0.05 were considered significant. All statistical analyses were performed using GraphPad Prism version 9 (GraphPad software).

Results

Study population

The AAV cohort included 23 patients comprising EGPA and MPA in a similar prevalence (39%, both) while GPA represented minor cases (Table I). ANCA have been revealed in almost 70% of patients, mainly p-ANCA. None of patients was ANA positive. The mean age at AAV diagnosis was 60.9 ± 8.7 years while time from diagnosis to last follow-up was 9.6 ± 9.1 years with 25% of the cohort had one or more relapse. None of patients had reduced C3 and/or C4 at the time of the study nor significant 24-h proteinuria. Lung involvement represented the prevalent clinical finding followed by ear-nose-throat (ENT) and peripheral nervous system (PNS, Table I). Rare cases of gut and heart complications have been documented. No differences in clinical manifestations were detected between ANCA-positive and ANCA-negative patients. At study visit, only 4 patients (2%) had been off all therapy for more than 2 years during their follow-up.

A total of 46 eyes from AAV patients were analyzed. The BCVA values of AAV patients were within the normal range in each eye (0.01 ± 0.1 , for both) and similar to those in HC (0.013 ± 0.03 , for both). Furthermore, IOP in AAV patients (16.5 ± 3 right eyes, 16.7 ± 2.9 left eyes) were similar to IOP in HC (16 ± 3 both eyes).

Retinal vessel density by OCTA

Retinal vessel density (VD) in superficial whole (SWD) and superficial parafoveal vascular plexi (SPFD) were significantly decreased in AAV patients compared to HC ($P=0.02$ and $P=0.01$, respectively, Fig. 1A-B, Table II). Furthermore, deep whole (DWD) and deep parafoveal vessel density (DPFD) were strongly reduced in AAV patients than HC ($P<0.0001$ for both, Fig. 1C-D, Table II). Representative scans from an AAV patient and a HC were reported in Fig. 1 (E-G from a patient and F-H from a HC). No significant difference in foveal vascular density occurred between AAV and HC, in both deep and superficial scans (Table II).

In AAV patients, significant inverse correlations emerged between VDI and SPFD (Pearson's $r -0.4$, $P=0.03$, Fig. 2A), DWD (Pearson's $r -0.5$, $P=0.003$, Fig. 2B), and DPFD (Pearson's $r -0.4$, $P=0.02$, Fig. 2C). Moreover, BVAS correlated directly with VDI (Pearson's $r -0.6$, $P=0.001$) and FFS (Pearson's $r -0.4$, $P=0.01$). Accordingly, BVAS was inversely correlated with disease duration (Pearson's $r -0.4$, $P=0.01$) and directly with VDI (Pearson's $r -0.6$, $P=0.0003$).

No correlations resulted between capillary density and complement components nor with age, age at the onset, disease duration, and diagnostic delay.

There were no differences in FAZ areas between the AAV patients and HC (Table II). In addition, retinal thickness measured by OCT was similar between AAV patients and HC (Table III).

Naifold evaluation with NVC

NCV investigation documented non-specific pattern abnormalities in 82.6% ($n=19/23$) of AAV patients, with no differences from HC (75%, $n=15/20$). Analyzing the

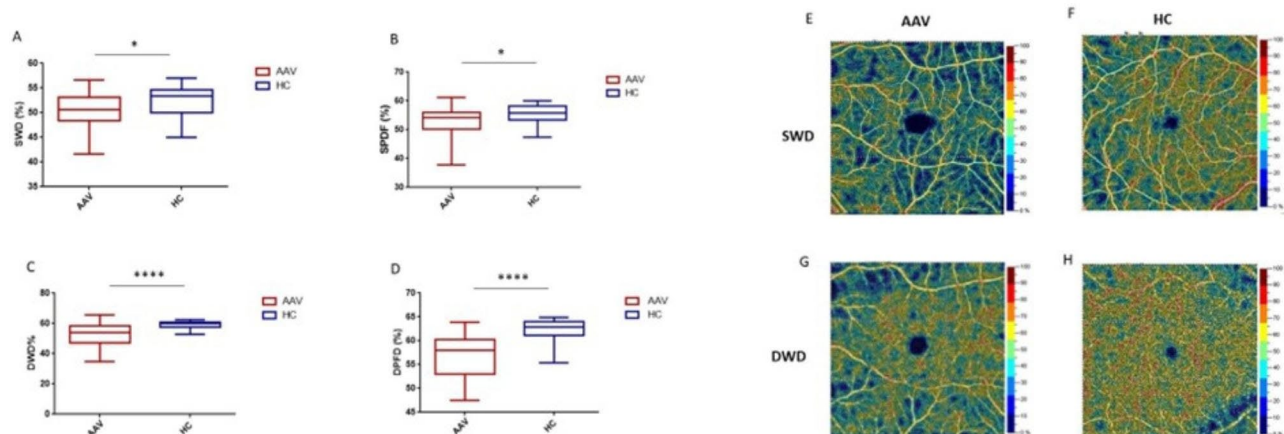

Fig. 1 Superficial and deep retinal vessel density by optical coherence tomography angiography (OCT-A). Vessel density measures from patients (AAV) and controls (HC): in panel A, superficial whole density (SWD); in panel B, superficial parafoveal density (SPFD); in panel C, deep whole density (DWD); in panel D, deep parafoveal density (DPFD). Representative scans from OCT-A: in panels E and G, scans from a patient with Anti-neutrophil cytoplasm autoantibodies (ANCA)-vasculitides (AAV); in panels F and H, scans from a HC. Continuous variables were compared using the parametric unpaired T test (* $p < 0.05$, **** $p < 0.0001$)

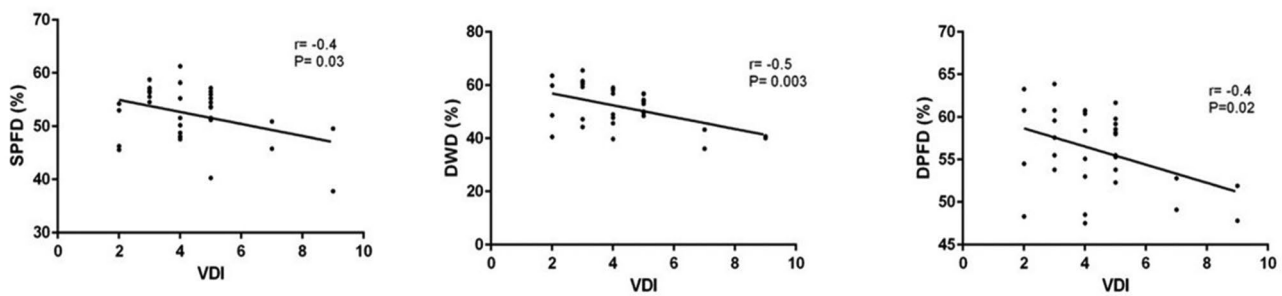

Fig. 2 Correlations between Vasculitis Damage Index and Retinal Vessel Density. Correlations between Vasculitis Damage Index (VDI) and superficial parafoveal density (SPFD) in panel A, deep whole density (DWD) in panel B, and deep parafoveal density (DPFD) in panel C. The significance of any correlation was determined by Pearson's correlation test

type of alterations detected, almost all the cohort of patients showed pericapillary edema (69.6%, $n=16/23$) and tortuosity (65.2%, $n=15/23$). Similar prevalences resulted in HC (edema 60%, $n=12/20$; tortuosity 65%, $n=13/20$). Dilated capillaries were detectable in 17.4% ($n=4/23$) of AAV and in 10% ($n=2/20$) of HC. Rare cases of microhemorrhages (8.7%) and ectasias (8.7%) were recorded only in AAV cohort. No cases of megacapillaries, empty dermal papillae, and/or neoangiogenesis emerged in either group.

Functionally, half of the AAV population had slow flow (47.8%, $n=11/23$), while a quarter of these had a granular flow (26%, $n=6/23$). A similar distribution occurred in HC (slow flow in 35%, $n=7/20$; granular flow in 20%, $n=4/20$). Significant correlations between NVC changes and OCT-A abnormalities were not documented, nor between NCV findings and disease activity.

Discussion

We documented for the first time subclinical microvascular changes in retinal vascular network from AAV patients and described significant correlations between vessel density abnormalities and AAV-disease damage.

As known, systemic vasculitis can present with a variety of clinical features, also including ocular changes [47–49]. In AAV, the increased morbidity and mortality is related to the multi-organ involvement secondary to inflammation and necrosis of the small blood vessels: the early detection of organ damages is, thus, the key challenge in the management of these diseases [14, 15, 26, 49]. However, the detection of ocular involvement in AAV, unless dramatic, often recognizes a relevant diagnostic delay that leads to a worse prognosis for patients [50]. Our data support the utility of the OCT-A as a non-invasive tool to the early detection of retinal vascular abnormalities in AAV patients in whom both the cardiovascular and the complement-mediated inflammation might lead to retinal damages [51–53]. As reported from evidence in the literature, significant correlations occur between OCT-A abnormalities and disease activity

in systemic autoimmune diseases as SLE suggesting that retinal capillary plexi may represent the “sentinel” of the microvascular network involved in systemic inflammatory disorders [29–33]. Accordingly, we documented in our AAV cohort that disease damage resulted directly related with the BVAS-disease activity as well as the disease duration: interestingly, vessel density from AAV patients resulted negatively related with disease-related damage (assessed by VDI) suggesting that a higher disease activity a greater microvascular injury. BVAS is a comprehensive multisystem clinical assessment in AAV and includes eyes in terms of scleritis/episcleritis, conjunctivitis/blepharitis/keratitis, and uveitis. Also, retinal changes are analyzed in BVAS as vasculitis, thrombosis, exudate, hemorrhages: however, all these abnormalities in pre-symptomatic phases can be undiagnosed and, thus, can lead to subclinical chronic damages, at the same time [22, 25, 26]. In accordance with our findings, the OCT-A can be considered as a key diagnostic tool in the early detection of possible subclinical retinal changes in AAV by adding information on disease-damage and activity in pre-symptomatic patients.

Non-specific microvascular abnormalities have been described by NVC in most AAV patients, with no correlation with disease activity and damage. Accordingly, a recent study reported NVC-scleroderma patterns only in a small percentage of AAV patients [38]. Thus, preliminary data suggest that AAV patients present microvascular abnormalities at NVC, whose clinical relevance certainly requires further studies [38]. Moreover, in accordance with the hypothesis of a potential agreement between microvascular changes at retinal level and at nailfold bed, we analyzed both OCT-A and NVC measures and no relevant correlation resulted.

Main limitation of these findings is the sample size of the AAV cohort: a larger population is needed to better stratify patients based on AAV type and, thus, clinical phenotype, comorbidities, and concomitant therapies. In addition, there are also risks for selection bias including the fact that the study cohort comprised highly selected

Table 1 Data from the study population

	AAV (n=23)	HC (n=20)
GPA (N/%)	5/22	N/A
EGPA (N/%)	9/39	N/A
MPA (N/%)	9/39	N/A
Age at the study (mean \pm SD)	60.9 \pm 8.7	57.9 \pm 10.7
M:F	0.8	1
Disease duration (yrs, mean \pm SD)	9.6 \pm 9.1	N/A
Clinical Features		
ENT	15/65	N/A
Kidney	4/17	N/A
Heart	4/17	N/A
Lung	21/91	N/A
Skin	6/26	N/A
Joint	9/39	N/A
Myalgia	7/30	N/A
PNS	13/57	N/A
Gut	3/13	N/A
Laboratory Assays		
C3 (mg/dl)	125.4 \pm 20.8	N/A
C4 (mg/dl)	27.3 \pm 9.7	N/A
Elevated IgE (> 90 UI/ml)	3/13	N/A
c-ANCA (\geq 2,3 UI/ml)	5/21.8	N/A
p-ANCA (\geq 3,2 UI/ml)	8/34.8	N/A
glucose (mg/dl)	80.7 \pm 17.3	N/A
creatinine (mg/dl)	0.95 \pm 0.3	N/A
24-PTU (mg/24 h)	122.4 \pm 62.8	N/A
BVAS	3.3 \pm 2.5	N/A
VDI	4.5 \pm 1.5	N/A
FFS	0.3 \pm 0.4	N/A
Treatments		
Steroids	18/78	N/A
Hydroxychloroquine	1/4	N/A
c/b-DMARDs	17/74	N/A

Abbreviation: AAV, Anti-neutrophil cytoplasm autoantibodies (ANCA)-associated vasculitides; HC, healthy controls; GPA, granulomatosis with polyangiitis; EGPA, Eosinophilic granulomatosis with polyangiitis; MPA, microscopic polyangiitis; N/A, not applicable; SD, standard deviation; M, male; F, female; yrs, years; PNS, peripheral nervous system; C3/C4, complement; Ig, Immunoglobulin; p-ANCA, perinuclear-ANCA; c-ANCA, cytoplasmic-ANCA; 24-PTU, 24 hour proteinuria; BVAS, Birmingham Vasculitis Activity Score; VDI, Vasculitis Damage Index; FFS, Five Factor Score; c/bDMARDs, conventional synthetic/ biological disease-modifying antirheumatic drugs. Continuous variables are shown as means \pm SD, while categorical variables are absolute frequencies and percentages. Continuous variables were compared using the parametric unpaired t-test. Categorical variables were compared using the Chi-squared test or Fisher's exact test when appropriate

subjects without comorbidities, which is a rare condition in AAV patients. Furthermore, included AAV patients showed a mild disease, in a significant proportion without disease modifying treatments. Therefore, how applicable the present findings are in the real practice could be a challenge.

Conclusions

Our results may represent the first hypothesis-generating basis for defining the role of OCT-A in non-symptomatic AAV patients to obtain an early diagnosis of retinal involvement, an accurate detection of disease-damage, and a more tailored treatment and management of such rare and complex patients. In AAV patients, the role of NVC to define microvascular abnormalities requires further studies.

Table 2 Retinal vessel density by optical coherence tomography angiography (OCT-A)

OCT-A	AAV (R) (n=23)	AAV (L) (n=23)	AVV (B) (n=46)	HC (R) (n=20)	HC (L) (n=20)	HC (B) (n=40)
SWD mean ± SD	49.5 ± 3.3 *	50.5 ± 3.8 *	50 ± 3.7 *	52.4 ± 2.9	51.7 ± 3.6	52 ± 3.3
SWD min-max	41.6–53.8 *	42.9–56.6 *	41.6–56.6 *	46.6–56.9	45.9–57	45–57
SPFD mean ± SD	51.7 ± 5.3 *	52.9 ± 5 *	52.3 ± 5.3 *	55.6 ± 2.8	54.4 ± 3.9	55 ± 3.4
SPFD min-max	37.8–58.2 *	40.3–61.3 *	37.8–61.3 *	48–59.1	47.4–60	47.4–60.6
DWD mean ± SD	51.5 ± 8 ****	51.7 ± 7.2 ****	51.6 ± 7.6 ****	58.4 ± 3.4	58.6 ± 3.6	58.5 ± 3.5
DWD min-max	36.1–63.5 ****	39.8–65.5 ****	36.1–65.5 ****	47.7–62.2	49.6–63.2	47.7–63.2
DPFD mean ± SD	56.2 ± 4.7 ****	56 ± 4.5 ****	56.1 ± 4.7 ****	61.4 ± 2.8	61.3 ± 4.2	61.4 ± 3.5
DPFD min-max	47.5–63.3 ****	47.8–63.9 ****	47.5–63.9 ****	53.3–64	51.2–66.6	51.2–66.6
FAZ mean ± SD	0.32 ± 0.23	0.27 ± 0.1	0.28 ± 0.1	0.23 ± 0.1	0.23 ± 0.1	0.23 ± 0.09

Abbreviation: OCT-A, optical coherence tomography angiography; AAV, Anti-neutrophil cytoplasm autoantibodies (ANCA)-vasculitides; HC, healthy controls; R, right; L, left; B, both; SWD, superficial whole density; SPFD, superficial parafoveal density; DWD, deep whole density; DPFD, deep parafoveal density; FAZ, Foveal avascular zone. Continuous variables are shown as means ± SD and range min-max. * AAV vs. HC (* p < 0.05, **** p < 0.0001)

Table 3 Retinal thickness by optical coherence tomography (OCT) scans

	AAV (R) (n=23)	AAV (L) (n=23)	AVV (B) (n=46)	HC (R) (n=20)	HC (L) (n=20)	HC (B) (n=40)
FT (µm) mean ± SD	254.6 ± 20.3	254.5 ± 20.5	254.5 ± 20	258 ± 17.5	262.6 ± 20.9	260 ± 19
FT (µm) min-max	221–293	223–302	221–302	237–294	220–296t	220–296
PFT (µm) mean ± SD	324.6 ± 14	323.6 ± 12.8	324 ± 13.2	319 ± 13.8	322.6 ± 10.5	320.9 ± 12.3
PFT (µm) min-max	301–341	304–242	301–342	297–351	299–344	297–351

Abbreviation: AAV, Anti-neutrophil cytoplasm autoantibodies (ANCA)-vasculitides; HC, healthy controls; R, right; L, left; B, both; FT: Foveal Thickness; PFT: Parafoveal thickness. Continuous variables are shown as means ± SD and range min-max

Abbreviations

AAV	ANCA-associated vasculitides
ANA	anti-nuclear antibodies
ANCA	anti-neutrophil cytoplasm autoantibodies
c-ANCA	cytoplasmic ANCA
p-ANCA	perinuclear ANCA
BCVA	best-corrected visual acuity
BVAS	Birmingham Vasculitis Activity Score
C3	complement components C3
C4	complement components C4
CLIA	chemiluminescent Immunoassay
CSS	Churg-Strauss Syndrome
DPFD	deep parafoveal vessel density
DWD	deep whole vessel density
EGPA	eosinophilic granulomatosis with polyangiitis
ENT	ear-nose-throat
ETDRS	Early Treatment of Diabetic Retinopathy Study
FAZ	Foveal avascular zone
FFS	Five Factor Score
GPA	granulomatosis with polyangiitis
HC	healthy controls
IFA	immunofluorescence assay
Ig	Immunoglobulin
IOP	intraocular pressure
MPA	microscopic polyangiitis
MPO	myeloperoxidase
NVC	naifold video-capillaroscopy
OCT-A	optical coherence tomography angiography
PNS	peripheral nervous system
PR3	proteinase 3
RF	rheumatoid factor
SLE	Systemic Lupus Erythematosus
SPFD	superficial parafoveal vessel density
SWD	superficial whole vessel density
VD	vessel density
VDI	Vasculitis Damage Index

Acknowledgements

Everyone who contributed significantly to this study has been listed.

Author contributions

PT and MC have made substantial contributions to the conception, design of the work, and interpretation of data. ADA, CN⁽¹⁾, and MDM have made the acquisition and analysis of the data. EG, SM, and BK have made helped with the acquisition of the data. PT and ADA drafted the work, MC and MSC revised it. PC contributed to the review and the editing. CN⁽²⁾ and AB have made supervision and project administration. All authors read and approved the final version of the manuscript.

Funding

Not applicable for that section.

Data Availability

The data presented in this study are available on request from the corresponding author.

Declarations

Ethics approval and consent to participate

.

Informed consent

was obtained from all subjects and the study was approved by the scientific ethic committee of the Tor Vergata University Hospital in Rome (Italy).

Consent for publication

Written informed consent for publication of their clinical details was obtained from the patient.

Conflict of interest

The authors have declared that no competing interests exist.

Author details

¹Rheumatology, Allergology and Clinical Immunology, Department of "Medicina dei Sistemi", University of Rome Tor Vergata, Rome 00133, Italy

²Ophthalmology Unit, Department of Experimental Medicine, University of Rome Tor Vergata, Rome 00133, Italy

Received: 16 February 2023 / Accepted: 18 June 2023

Published online: 10 July 2023

References

- Yates M, Watts R. ANCA-associated vasculitis. *Clin Med (Lond)*. 2017;17(1):60–4.
- Kronbichler A, Lee KH, Denicolò S, Choi D, Lee H, Ahn D, et al. Immunopathogenesis of ANCA-Associated Vasculitis. *Int J Mol Sci*. 2020;21(19):7319.
- Jennette JC, Falk RJ, Bacon PA, Basu N, Cid MC, Ferrario F et al. 2012 revised International Chapel Hill Consensus Conference Nomenclature of Vasculitides. *Arthritis Rheum*. 2013;65(1):1–11.
- Banerjee P, Jain A, Kumar U, Senapati S. Epidemiology and genetics of granulomatosis with polyangiitis. *Rheumatol Int*. 2021;41(12):2069–89.
- Gioffredi A, Maritati F, Oliva E, Buzio C. Eosinophilic granulomatosis with polyangiitis: an overview. *Front Immunol*. 2014;5:549.
- Kallenberg CG. The diagnosis and classification of microscopic polyangiitis. *J Autoimmun*. 2014;48–49:90–3.
- Fijolek J, Wiatr E. Antineutrophil cytoplasmic antibodies (ANCA) - their role in pathogenesis, diagnosis, and treatment monitoring of ANCA-associated vasculitis. *Cent Eur J Immunol*. 2020;45(2):218–27.
- Fagni F, Bello F, Emmi G. Eosinophilic granulomatosis with polyangiitis: dissecting the pathophysiology. *Front Med (Lausanne)*. 2021;8:62777.
- Sinico RA, Di Toma L, Maggiore U, Bottero P, Radice A, Tosoni C, et al. Prevalence and clinical significance of antineutrophil cytoplasmic antibodies in Churg-Strauss syndrome. *Arthritis Rheum*. 2005;52:2926–35.
- Chen Y, Guo X, Zhou J, Li J, Wu Q, Yang H, et al. Cardiac involvement in Eosinophilic Granulomatosis with Polyangiitis: a retrospective study in the Chinese Population. *Front Med (Lausanne)*. 2020;7:583944.
- Flossmann O, Bacon P, de Groot K, Jayne D, Rasmussen N, Seo P, et al. Development of comprehensive disease assessment in systemic vasculitis. *Ann Rheum Dis*. 2007;66(3):283–92.
- Exley AR, Bacon PA, Luqmani RA, Kitas GD, Gordon C, Savage CO, et al. Development and initial validation of the vasculitis damage index for the standardized clinical assessment of damage in the systemic vasculitides. *Arthritis Rheum*. 1997;40(2):371–80.
- Foster LD, Nyugen M, Margolin E. Conjunctivitis, episcleritis and anterior uveitis as the first presenting features of granulomatosis with polyangiitis. *BMJ Case Rep*. 2021;14(10):e243558.
- Macarie SS, Kadar A. Eye involvement in ANCA positive vasculitis. *Rom J Ophthalmol*. 2020;64(1):3–7.
- Kubal AA, Perez VL. Ocular manifestations of ANCA-associated vasculitis. *Rheum Dis Clin North Am*. 2010;36(3):573–86.
- Wang M, Khurana RN, Sadda SR. Central retinal vein occlusion in Wegener's granulomatosis without retinal vasculitis. *Br J Ophthalmol*. 2006;90:1435–6.
- Venkatesh P, Chawla R, Tewari HK. Hemiretinal vein occlusion in Wegener's granulomatosis. *Eur J Ophthalmol*. 2003;13:722–5.
- Iida T, Spaide RF, Kantor J. Retinal and choroidal arterial occlusion in Wegener's granulomatosis. *Am J Ophthalmol*. 2002;133:151–2.
- Dagi LR, Currie J. Branch retinal artery occlusion in the Churg-Strauss syndrome. *J Clin Neuroophthalmol*. 1985;5:229–37.
- De Salvo G, Li Calzi C, Anastasi M, Lodato G. Branch retinal vein occlusion followed by central retinal artery occlusion in Churg-Strauss syndrome: unusual ocular manifestations in allergic granulomatous angiitis. *Eur J Ophthalmol*. 2009;19(2):314–7.
- Türkçuoğlu P, Isik A, Deniz N, Turgut B, Kan EK. Central retinal artery occlusion in an ANCA negative Churg-Strauss syndrome patient. *Int Ophthalmol*. 2007;27(6):369–71.
- Takagi M, Kobayashi T, Kida T, Takai N, Shoda H, Maruyama K, et al. Development of central retinal artery occlusion accompanied by choroidal folds in a patient with antineutrophil cytoplasmic antibody-associated vasculitis: a case report. *Med (Baltim)*. 2020;99(35):e21934.
- Reddy AK, Lau MK, Sieck EG, Kolfenbach JR, Palestine AG. Retinal artery occlusion followed by contralateral amaurosis fugax in association with eosinophilic granulomatosis with polyangiitis (Churg-Strauss syndrome). *Am J Ophthalmol Case Rep*. 2020 Apr;8:18:100683.
- Kumano Y, Yoshida N, Fukuyama S, Miyazaki M, Enaida H, Matsui T. Central retinal artery occlusion in a patient with ANCA-negative Churg-Strauss syndrome. *Clin Ophthalmol*. 2012;6:1225–8.
- Lozano-López V, Rodríguez-Lozano B, Losada-Castillo MJ, Delgado-Frías E, Dopazo-Luque D, Serrano-García M. Central retinal artery occlusion in Wegener's granulomatosis: a diagnostic dilemma. *J Ophthalmic Inflamm Infect*. 2011;1(2):71–5.
- Asako K, Takayama M, Kono H, Kikuchi H. Churg-Strauss syndrome complicated by central retinal artery occlusion: case report and a review of the literature. *Mod Rheumatol*. 2011;21(5):519–23.
- Costello F, Gilberg S, Karsh J, Burns B, Leonard B. Bilateral simultaneous central retinal artery occlusions in Wegener granulomatosis. *J Neuroophthalmol*. 2005;25(1):29–32.
- Nikandish M, Saremi Z. ANCA-Negative Churg-Strauss Syndrome presenting as bilateral central retinal artery occlusion: a Case Report. *Turk J Ophthalmol*. 2021;51(2):127–30.
- Neto TS, Neto ED, Balbi GG, Signorelli F, Higashi AH, Monteiro MLR, et al. Ocular findings in asymptomatic patients with primary antiphospholipid syndrome. *Lupus*. 2022;31(14):1800–7.
- Conigliaro P, Cesareo M, Chimenti MS, Triggianese P, Canofari C, Aloe G, et al. Response to 'OCTA, a sensitive screening for asymptomatic retinopathy, raises alarm over systemic involvements in patients with SLE' by Mizuno et al. *Ann Rheum Dis*. 2020;79(2):e18.
- Triggianese P, Cesareo M, Guarino MD, Conigliaro P, Chimenti MS, Cedola F, et al. Evaluation of retinal microvascular perfusion in hereditary angioedema: a case-control study. *Orphanet J Rare Dis*. 2020;15(1):20.
- Triggianese P, Di Marino M, Nesi C, Greco E, Modica S, Chimenti MS, et al. Subclinical signs of retinal involvement in Hereditary Angioedema. *J Clin Med*. 2021;10(22):5415.
- Carnevali A, Giannaccare G, Gatti V, Battaglia C, Randazzo G, Yu AC, et al. Retinal microcirculation abnormalities in patients with systemic sclerosis: an explorative optical coherence tomography angiography study. *Rheumatology (Oxford)*. 2021;60(12):5827–32.
- Smith V, Herrick AL, Ingegnoli F, Damjanov N, De Angelis R, Denton CP, et al. Standardisation of nailfold capillaroscopy for the assessment of patients with Raynaud's phenomenon and systemic sclerosis. *Autoimmun Rev*. 2020 Mar;19(3):102458.
- Mishra A, Grover C, Singal A, Narang S, Das GK. Nailfold capillary changes in newly diagnosed hypertensive patients: an observational analytical study. *Microvasc Res*. 2021;136:104173.
- Taniguchi EV, Almeida INF, Gracitelli CBP, Agapito C, Zett C, Sant'Ana L et al. Peripheral microvascular abnormalities Associated with Open Angle Glaucoma. *Ophthalmol Glaucoma*. 2022;5:2589-4196(22)00205-8.
- Latalaska M, Bartosińska J, Kosior-Jarecka E, Krasowska D, Mackiewicz J. Nailfold Videocapillaroscopy in patients with Central Serous Chorioretinopathy and its relationship to morphological and functional findings. *J Clin Med*. 2020;9(12):3891.
- Matsuda S, Kotani T, Wakura R, Suzuka T, Kuwabara H, Kiboshi T, et al. Examination of nailfold videocapillaroscopy findings in ANCA-associated vasculitis. *Rheumatology (Oxford)*. 2022;143:104406.
- Jennette JC, Falk RJ, Andrassy K, Bacon PA, Churg J, Gross WL, et al. Nomenclature of systemic vasculitides: the proposal of an international consensus conference. *Arthritis Rheum*. 1994;37:187–92.
- Conigliaro P, Triggianese P, Draghessi G, Canofari C, Aloe G, Chimenti MS, et al. Evidence for the detection of subclinical retinal involvement in systemic Lupus Erythematosus and Sjögren Syndrome: a potential association with therapies. *Int Arch Allergy Immunol*. 2018;177(1):45–56.
- Luqmani RA, Bacon PA, Moots RJ, Janssen BA, Pall A, Emery P, et al. Birmingham Vasculitis Activity score (BVAS) in systemic necrotizing vasculitis. *QJM*. 1994;87:671–8.
- Guillevin L, Pagnoux C, Seror R, Mahr A, Mouthon L, Le Toumelin P, et al. The five-factor score revisited: assessment of prognoses of systemic necrotizing vasculitides based on the french Vasculitis Study Group (FVSG) cohort. *Medicine*. 2011;90:19–27.
- Early Treatment Diabetic Retinopathy Study design and baseline patient characteristics. ETRS report number 7. *Ophthalmology*. 1991;98(5 Suppl):741–56. [https://doi.org/10.1016/s0161-6420\(13\)38009-9](https://doi.org/10.1016/s0161-6420(13)38009-9).

44. Stevens S, Gilbert C, Astbury N. How to measure intraocular pressure: applanation tonometry. *Community Eye Health*. 2007;20(64):74–5.
45. Samara WA, Say EA, Khoo CT. Correlation of foveal avascular zone size with foveal morphology in normal eyes using optical coherence tomography angiography. *Retina*. 2015;35:2188–95.
46. Cesareo M, Giannini C, Di Marino M, Aloe G, Martucci A, Aiello F, et al. Optical coherence tomography angiography in the multimodal assessment of the retinal posterior pole in autosomal dominant optic atrophy. *Acta Ophthalmol*. 2022 May;100(3):e798–e806.
47. Orazbekov L, Issergepova B, Assainova M, Ruslanuly K. Granulomatosis with polyangiitis with ocular manifestations. *Case Rep Ophthalmol*. 2021;12(1):98–104.
48. Huvard MJ, Pecan PE, Palestine AG. The clinical characteristics of noninfectious occlusive retinal vasculitis. *Ophthalmol Retina*. 2022;6(1):43–8.
49. Andrada-Elena M, Ioana TT, Mihaela FM, Irina-Elena C, Andrei TI, Florian B. Wegener's granulomatosis with orbital involvement: case report and literature review. *Rom J Ophthalmol*. 2021;65(1):93–7.
50. Turk MA, Hayworth JL, Nevskaya T, Pope JE. Ocular manifestations in rheumatoid arthritis, connective tissue Disease, and Vasculitis: a systematic review and metaanalysis. *J Rheumatol*. 2021;48(1):25–34.
51. Mehta S, Chitnis N, Medhekar A. Utility of Optical Coherence Tomography Angiography (OCTA) in granulomatosis with polyangiitis. *Cureus*. 2022;14(2):e22612.
52. Liu T, Lin W, Shi G, Wang W, Feng M, Xie X, et al. Retinal and choroidal vascular perfusion and thickness measurement in Diabetic Retinopathy patients by the swept-source Optical Coherence Tomography Angiography. *Front Med (Lausanne)*. 2022 Mar;18:9:786708.
53. Ermurat S, Koyuncu K. Evaluation of subclinical retinal microvascular changes in systemic lupus erythematosus patients using optical coherence tomography angiography and its relationship with disease activity. *Lupus*. 2022;31(5):541–54.

Publisher's Note

Springer Nature remains neutral with regard to jurisdictional claims in published maps and institutional affiliations.