

Clinical Study

One-Stage Reconstruction of Scalp after Full-Thickness Oncologic Defects Using a Dermal Regeneration Template (Integra)

Barbara De Angelis,¹ Pietro Gentile,^{1,2} Eleonora Tati,¹ Davide J. Bottini,¹ Ilaria Bocchini,¹ Fabrizio Orlandi,¹ Giampiero Pepe,¹ Chiara Di Segni,¹ Giulio Cervelli,¹ and Valerio Cervelli¹

¹Department of Plastic and Reconstructive Surgery, University of Rome "Tor Vergata", 00133 Rome, Italy

²Catholic University "Our Lady of Good Counsel", Tirana, Albania

Correspondence should be addressed to Pietro Gentile; pietrogentile2004@libero.it

Received 20 May 2015; Revised 24 September 2015; Accepted 20 October 2015

Academic Editor: Feng Chen

Copyright © 2015 Barbara De Angelis et al. This is an open access article distributed under the Creative Commons Attribution License, which permits unrestricted use, distribution, and reproduction in any medium, provided the original work is properly cited.

The use of Dermal Regeneration Template (DRT) can be a valid alternative for scalp reconstruction, especially in elderly patients where a rapid procedure with an acceptable aesthetic and reliable functional outcome is required. We reviewed the surgical outcome of 20 patients, 14 (70%) males and 6 (30%) females, who underwent application of DRT for scalp reconstruction for small defects (group A: mean defect size of 12.51 cm²) and for large defects (group B: mean defect size of 28.7 cm²) after wide excision of scalp neoplasm (basal cell carcinoma and squamous cell carcinoma). In group A, the excisions were performed to the galeal layer avoiding pericranium, and in group B the excisions were performed including pericranium layer with subsequent coverage of the exposed bone with local pericranial flap. In both the groups (A and B) after the excision of the tumor, the wound bed was covered with Dermal Regeneration Template. In 3 weeks we observed the complete healing of the wound bed by secondary intention with acceptable cosmetic results and stable scars. Scalp reconstruction using a DRT is a valid coverage technique for minor and major scalp defects and it can be conducted with good results in elderly patients with multiple comorbidities.

1. Introduction

Reconstruction of the scalp after tumor excision may include any of the following techniques: secondary granulation [1]; side-to-side closure [2]; the use of an advancement flap [3], rotation flap [4], or transposition flap [5]; tissue expansion; locoregional [6] or free flaps [7–9]; or the use of a split-thickness skin graft (STSG) or full-thickness skin graft (FTSG) [10]. Choosing one technique depends on anatomic and patient-related factors. Anatomic factors include the laxity of local tissue surrounding the defect and the depth of the wound bed. Patient-related factors include physical and mental conditions, comorbidities, patient's expectations, and ability to take care of the reconstructed defect.

Granulation of the wound bed is dedicated to patients that have the desire of minimal amount of surgery, do not have the ability of an adequate postoperative care, and have comorbidities factors that interfere with the wound healing. This healing technique is only dedicated to superficial defects especially without bone exposure.

Good candidates for side-to-side closure are patients with very small defect that can be closed without significant tension and can be easily closed primarily [2].

Local flaps [11] (rotation, advancement, and transposition flaps) can be useful for reconstruction of small defect size; to create flaps, redundant tissue surrounding the wound is required; the scalp usually does not have significant redundant tissue to harvest local flaps. Sometimes tissue expansion

can be useful for reconstruction using local flap but the discomfort for the patient is very high and this technique cannot be dedicated to elderly patients [12, 13]. In general for large defects of the scalp random pattern flaps [14, 15] have limited applications and locoregional or free flaps are preferred. Anyway these last two types of flaps have high risk of complications especially in old patients considering factors related to the surgery technique and to the postoperative care; sometimes for patients with multiple comorbidities and large defect size after tumor excision the best choice is skin grafting [10]. Anyway, skin grafts can be prone to contraction and they leave a contour deficit and are less reliable and robust when used on large areas of exposed bone because they can easily necrotize and be infected [10].

We can assume that reconstruction of large scalp defects especially in elderly patients with multiple comorbidities presents a challenge for the surgeon. Actually for these patients a valid solution can be the use of Dermal Regeneration Template to cover defects of the scalp [16].

The Integra Dermal Regeneration Template (DRT) was introduced into clinical practice in Europe in 1996 by Yannas and Burke's component analysis in 1970 [17–19].

Since its development DRT has been mainly used in burns wounds and for the treatment of chronic wounds with great success [20]; from 2005 DRT has been used to cover complex scalp defects following excision of malignant tumors [21].

Dermal Regeneration Template is an artificial dermis manufactured as a synthetic bilaminate (Integra Double Layer) composed of a bovine collagen lattice covalently linked to chondroitin-6-sulfate and covered with a synthetic polysiloxane polymer (silicone) epidermis [22].

Fibroblasts, macrophages, lymphocytes, and endothelial cells migrate from surrounding host tissue into the artificial dermis, vascularize it, and, finally, replace it.

The usual practice for coverage of scalp defect with Integra Double Layer is the excision of small tumors sparing pericranium, apposition of DRT subsequently after the removal of silicone positioning of thin skin grafting; instead, in large defects the excision of tumor is conducted to the pericranium, after burring the bone with drill, covering the bone with DRT, and subsequently positioning of the skin graft after the removal of the silicone layer [23–25].

In our paper, we studied 20 elderly patients with multiple comorbidities and with extended defects of the scalp area who had been treated with Integra between July 2013 and June 2014 at the Department of Plastic Surgery, Policlinico Casilino, University of Rome Tor Vergata.

We did not cover the DRT after the removal of silicone layer with skin graft but we evaluated the effective result of reepithelization by secondary intention.

We also evaluated a new technique for coverage of the exposed calvaria bone after wide tumor excision with local pericranial flap and its important role in the attachment of DRT to the bone.

2. Patients and Methods

Between July 2013 and June 2014, 20 patients (14 males and 6 females), mean age 80 years, affected by epithelial scalp cancer (4 with squamous cell carcinoma (SCC) and 16 with

basal cell carcinoma (BCC)) were treated at Plastic and Reconstructive Surgery Division of Policlinico Casilino, Tor Vergata University.

We divided the patients into two groups with two different surgical treatments: group A and group B.

In group A, we treated 10 patients with mean defect size of $12.51 \text{ cm}^2 \pm 4.4$ (SD) and maximum defect size of 19.62 cm^2 ; in group B we treated 10 patients with mean defect size of $28.7 \text{ cm}^2 \pm 13.5$ (SD) and maximum defect size of 65.94 cm^2 (Tables 1 and 2).

In this study we chose elderly patients older than 70 years with multiple concomitant diseases such as arterial hypertension, coronary heart disease, and atrial fibrillation; under antiplatelet drugs and permanent anticoagulation therapy; and with chronic renal failure, diabetes mellitus type II, smoking habits, and chronic lymphocytic leukemia. We excluded from our study patients with nonepithelial skin cancer.

We also excluded patients under the age of 70 or in good conditions as for them other types of reconstruction are suggested such as local flaps or free tissue transfer.

The subjective and objective assessment of the scars was performed using the Manchester Scar Scale (MSS). The Manchester Scar Scale was introduced by Beausang et al. in 1998. The scale has five parameters for the evaluation of the scar: color, skin texture, contour, distortion, and texture giving a score of 1 to 4 for all the parameters except for skin texture that is represented by score 1 or 2 (matte or shiny) and a Visual Analogue Scale (VAS) that describes the overall cosmetic appearance of the scars from excellent to poor, giving a score from 0 to 10. Scores from the 2 evaluations (five parameters plus VAS) are added together to give an overall score for the scar; the score range is from a minimum value of 4 for the best clinical scar to 28 representing clinically worse scar, which are shown as follows [26–28].

The Manchester Scar Scale (MSS) and a Visual Analogue Scale (VAS). They are as follows.

Excellent—Poor

(1) *Color (cf. to surrounding skin)*

Perfect—1
Slight mismatch—2
Obvious mismatch—3
Gross mismatch—4

(2) *Skin texture*

Matte (1)/Shiny (2)

(3) *Contour*

Flush with surrounding skin—1
Slightly proud/indented—2
Hypertrophic—3
Keloid—4

(4) *Distortion*

None—1
Mild—2
Moderate—3
Severe—4

TABLE 1: Group A. Details of 10 patients with mean defect size of $12.51 \text{ cm}^2 \pm 4.4$ (SD).

Group A					
Patients	Age	Gender	Comorbidities/smoke	Defect size (cm ²)	Tumor type
1	76	M	Arterial hypertension and antiplatelet drugs	4.90	BCC
2	75	M	Coronary heart disease, arterial hypertension, smoking habits, and antiplatelet drugs	7.06	BCC
3	79	M	Diabetes mellitus type II and smoking habits	19.62	BCC
4	72	F	Arterial hypertension	8.24	SCC
5	82	M	Coronary heart disease, arterial hypertension, and antiplatelet drugs	9.42	BCC
6	84	F	Atrial fibrillation, diabetes mellitus type II, arterial hypertension, and permanent anticoagulation	8.83	BCC
7	74	M	Arterial hypertension, renal failure, and smoking habits	12.36	BCC
8	78	M	Arterial hypertension	13.73	BCC
9	80	F	Arterial hypertension, diabetes mellitus type II, and smoking habits	15.7	BCC
10	77	F	Arterial hypertension, coronary heart disease, and antiplatelet drugs	17.66	BCC

TABLE 2: Group B. Details of 10 patients with mean defect size of $28.7 \text{ cm}^2 \pm 13.5$ (SD).

Patients	Age	Gender	Group B		Defect size (cm ²)	Tumor type
			Comorbidities/smoke			
1	83	M	Coronary heart disease, diabetes mellitus type II, and smoking habits		28.26	BCC
2	85	M	Chronic lymphocytic leukemia, renal failure, and arterial hypertension		65.94	SCC
3	79	M	Arterial hypertension and antiplatelet drugs		21.19	BCC
4	73	F	Diabetes mellitus type II and smoking habits		31.4	SCC
5	81	M	Coronary heart disease, arterial hypertension, and antiplatelet drugs		23.55	BCC
6	76	M	Arterial hypertension		21.19	BCC
7	74	M	Diabetes mellitus type II, arterial hypertension, atrial fibrillation, and permanent anticoagulation		22.96	BCC
8	82	F	Coronary heart disease, arterial hypertension, and smoking habits		27.47	SCC
9	89	M	Renal failure and diabetes mellitus type II		21.58	BCC
10	90	M	Renal failure, diabetes mellitus type II, and smoking habits		23.55	BCC

(5) *Texture*

Normal—1
 Just palpable—2
 Firm—3
 Hard—4.

2.1. *Surgical Procedure*

2.1.1. *First Step.* The procedures were carried out under local anesthesia for patients included in group A and under general anesthesia in group B.

A broad-spectrum intravenous antibiotic was given at induction and the administration was continued for the next 48 hours during hospitalization.

For all patients the hospitalization was at least 48 hours regarding general conditions of each patient. In group A the excisions were performed to the galeal layer, avoiding

the pericranium; in group B the excisions were performed including pericranium layer with exposure of the calvaria bone. After the excision the bed of the lesion was firstly checked for an accurate hemostasis; in group A the lesions were immediately covered with a single piece of Integra Double Layer (DL) ($5 \text{ cm} \times 5 \text{ cm}$), which has then been shaped to size (Figure 1), and in group B the lesions were covered with a local rotational pericranial flap and with a single piece of Integra Double Layer (DL) ($10 \text{ cm} \times 12.5 \text{ cm}$) which has then been shaped to size (Figure 2).

The removed tissue was marked for its orientation and sent for histology.

The Dermal Regeneration Template was then fenestrated with a scalpel blade 11 in order to reduce the accumulation of fluids. The sheets were applied to wound edges by 4-0 nonabsorbable sutures and secured with staples.

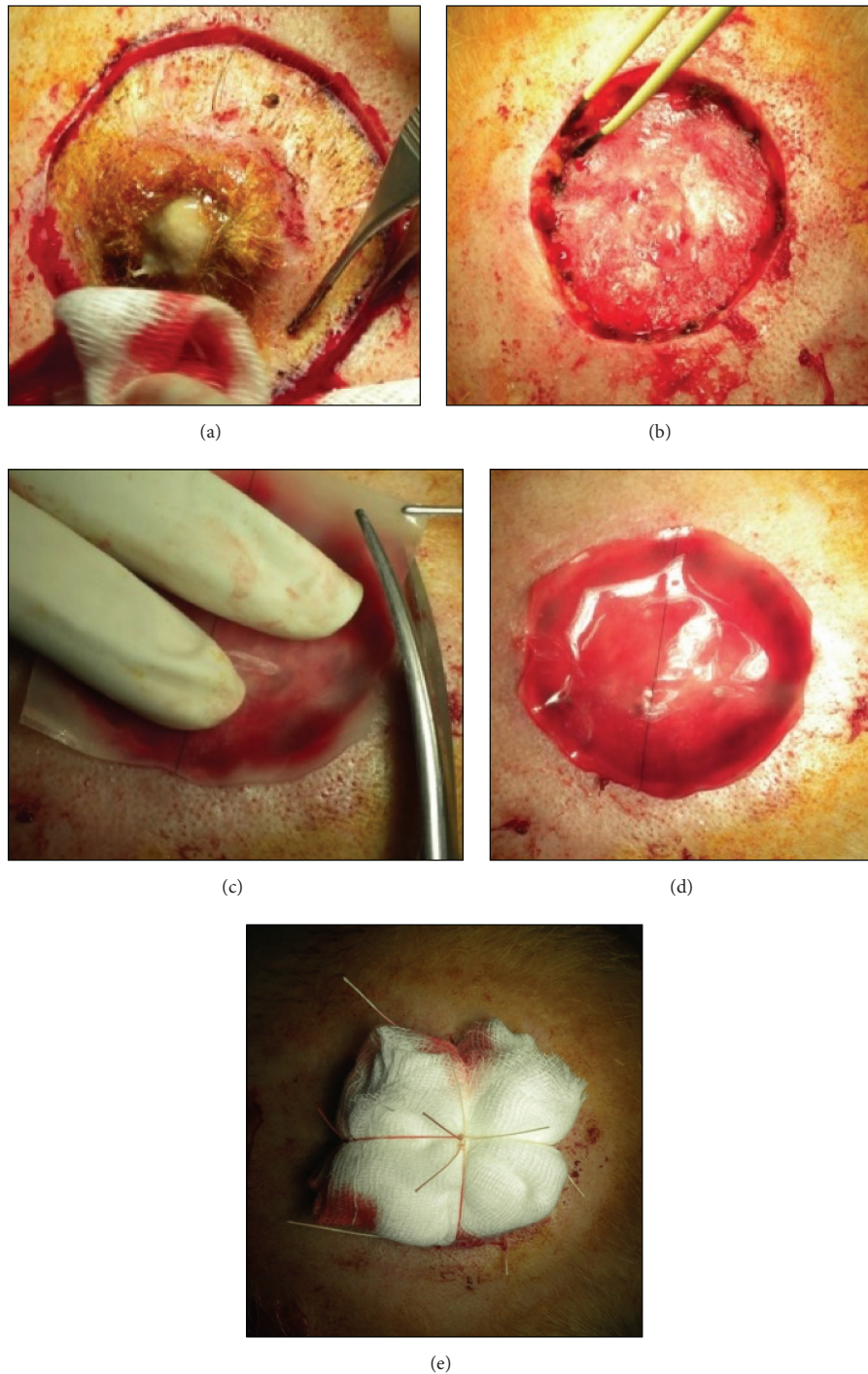

FIGURE 1: Patient of group A: (a) excision of the lesion including the galeal layer, avoiding the pericranium, (b) detail of loss of substance after the excision, (c) remodelling of a single piece of Integra Double Layer (DL) (5 cm × 5 cm), (d) Integra after remodelling which has then been shaped to size, and (e) moulage.

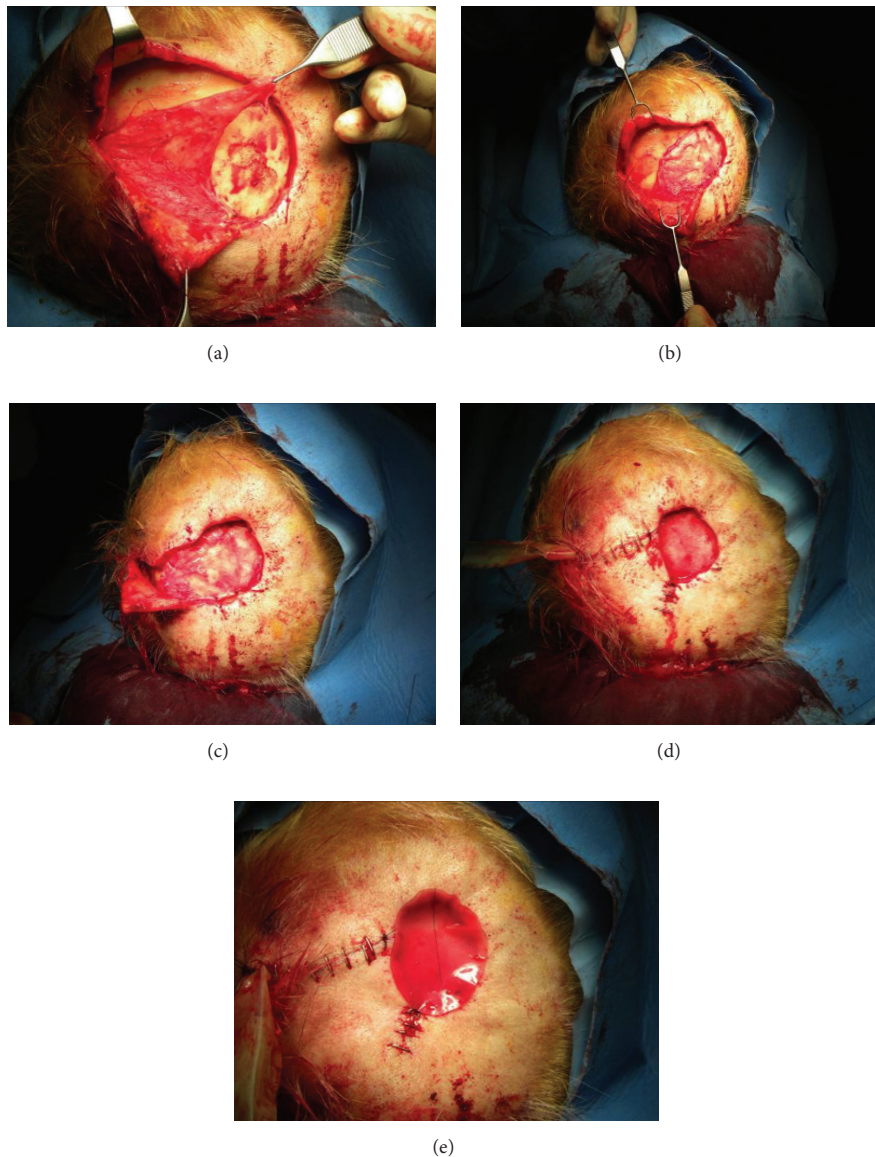

FIGURE 2: Patient of group B: (a) excision of the lesion including the pericranium, (b) harvesting of local pericranial flap, (c) phase of pericranial flap rotation, (d) local flap fixed, and (e) coverage with Integra Double Layer which has then been shaped to size.

Pressure dressing and occlusive bending were applied above Integra. Neither VAC therapy nor antiseptic medications have been used.

24 hours postoperatively the patient has taken the semisitting position (45°) in order to reduce the risk of hematomas.

Early discharge from hospital was encouraged; after the 48 hours of intravenous antibiotic therapy an oral therapy for 5 days was established.

Special care has been paid to the control of the wound bed in the days immediately following surgery in order to find any early signs of infection or side effect of the therapy.

The patients were visited after 5 days, and the outer dressing was removed for the first time to find out any potential or developing complications.

2.1.2. Second Step. After 3 weeks the template switched its color from dark red to light pink or vanilla, sign of a correct development of new derma. The outer silicone layer was peeled off, and the area was completely cleaned (Figure 3).

Excess granulation tissue was removed.

We educated the patients to make by themselves daily medications with hyaluronic acid gauze dressings and we

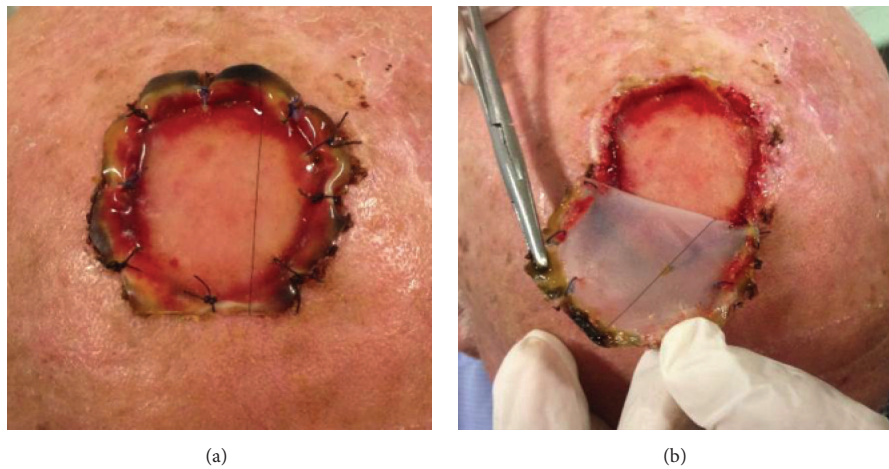

FIGURE 3: (a) Integra Double Layer after sixteen days and (b) removal of the silicone layer of Integra.

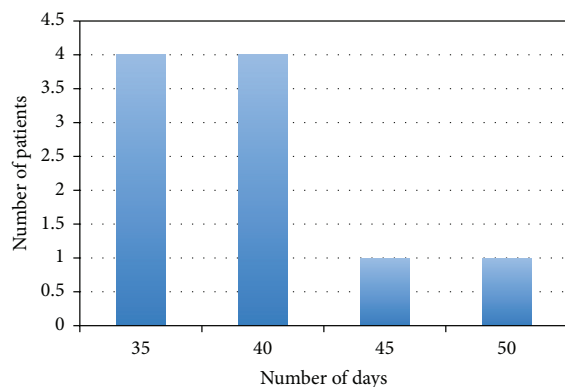

FIGURE 4: Patient of group A: reepithelization time.

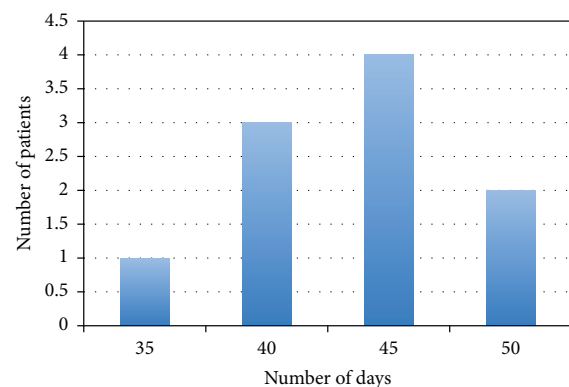

FIGURE 5: Patient of group B: reepithelization time.

ambulatorily checked the patients once a week until complete wound healing. For all patients clinical follow-up lasted 3 months, but for patients with histological diagnosis of squamous cell carcinoma a further ultrasonography of nodal stations was performed at the time of diagnosis and after 6 months from the reconstructive surgery.

3. Results

In group A the complete reepithelization time was achieved after 35 days postoperatively in 4 cases, 40 days in 4 cases, 45 days in 1 case, and 50 days in 1 case (Figure 4); in group B the complete reepithelization time was achieved after 35 days in 1 case, 40 days in 3 cases, 45 days in 4 cases, and 50 days in 2 cases (Figure 5). The mean postoperative reepithelization time was 42.5 ± 6.4 (SD) days for both groups.

The results of the Manchester Scar Scales (MSS) are summarized in Tables 3 and 4.

In group A we obtained a score of 8 representing the value of the best clinical scar and a score of 17 for the worst

clinical scar. The mean score of the MSS was 13.5 ± 2.6 (SD) representing a very good quality ($p < 0.05$) of the scars in patient with maximum defect size of the lesion of 19.62 cm^2 (Figure 6).

In group B we obtained a score of 9 representing the value of the best clinical scar and a score of 20 for the worst clinical scar. The mean score of the MSS was 15.1 ± 3.3 (SD) representing a valid result ($p < 0.05$), also in patients with bigger lesions (maximum defect size of 65.94 cm^2) reconstructed with local pericranial flap and Integra coverage (Figures 7 and 8).

Overall, patients expressed high satisfaction with the results of the DRT reconstruction of the soft-tissue scalp defects.

The average time of the surgery procedure for patients in group A was 30 minutes and in group B was 70 minutes.

In group A neither minor nor major complications were observed.

In group B there was one minor complication and one major complication: one patient under anticoagulant therapy

TABLE 3: The results of the Manchester Scar Scales (MSS) and Visual Analogue Scale (VAS) in group A.

Patients	Color	Skin texture	Contour	Group A		Scar score	VAS score	MSS score
				Distortion	Texture			
1	1	1	1	1	2	6	8	14
2	1	1	1	1	1	5	9	14
3	3	2	2	2	2	11	6	17
4	2	1	1	1	2	7	7	14
5	1	1	1	1	2	6	2	8
6	1	1	2	1	2	7	3	10
7	2	2	2	2	2	10	5	15
8	2	2	2	2	2	10	5	15
9	3	1	2	2	2	10	5	15
10	1	1	2	2	3	9	4	13
Mean	1.7	1.3	1.6	1.5	2	8.1	5.4	13.5
SD							2.1	2.6

TABLE 4: The results of the Manchester Scar Scales (MSS) and Visual Analogue Scale (VAS) in group B.

Patients	Color	Skin texture	Contour	Group B		Scar score	VAS score	MSS score
				Distortion	Texture			
1	2	1	2	2	2	9	4	13
2	3	2	2	2	3	12	7	19
3	2	2	1	1	2	8	4	12
4	2	2	3	2	2	11	6	17
5	2	1	2	2	2	9	6	15
6	1	2	1	1	1	6	3	9
7	2	2	2	2	2	10	5	15
8	3	1	1	3	3	11	6	17
9	2	1	2	2	2	9	5	14
10	3	2	2	3	3	13	7	20
Mean	2.2	1.6	1.8	2	2.2	9.8	5.3	15.1
SD							1.3	3.3

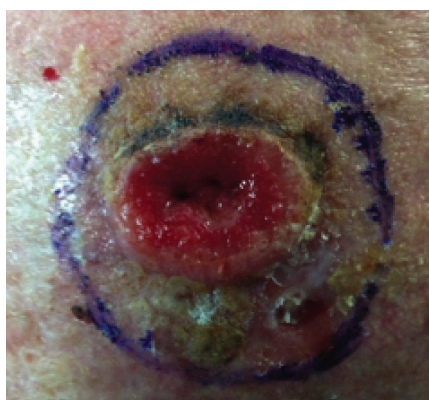

(a)

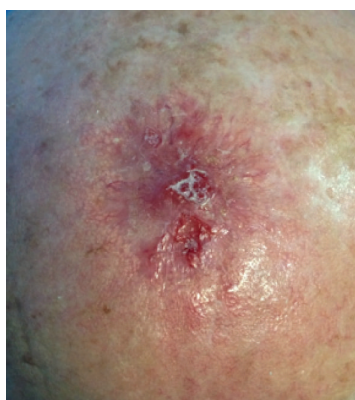

(b)

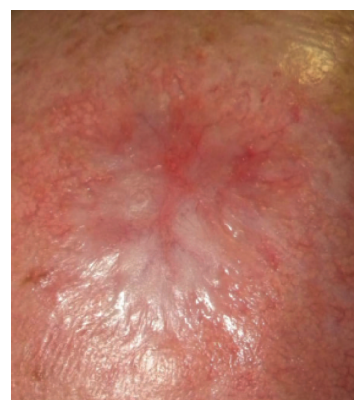

(c)

FIGURE 6: Patient number 1 of group A: (a) preoperative appearance with lesion, (b) postoperative appearance after 25 days, and (c) postoperative appearance after 35 days.

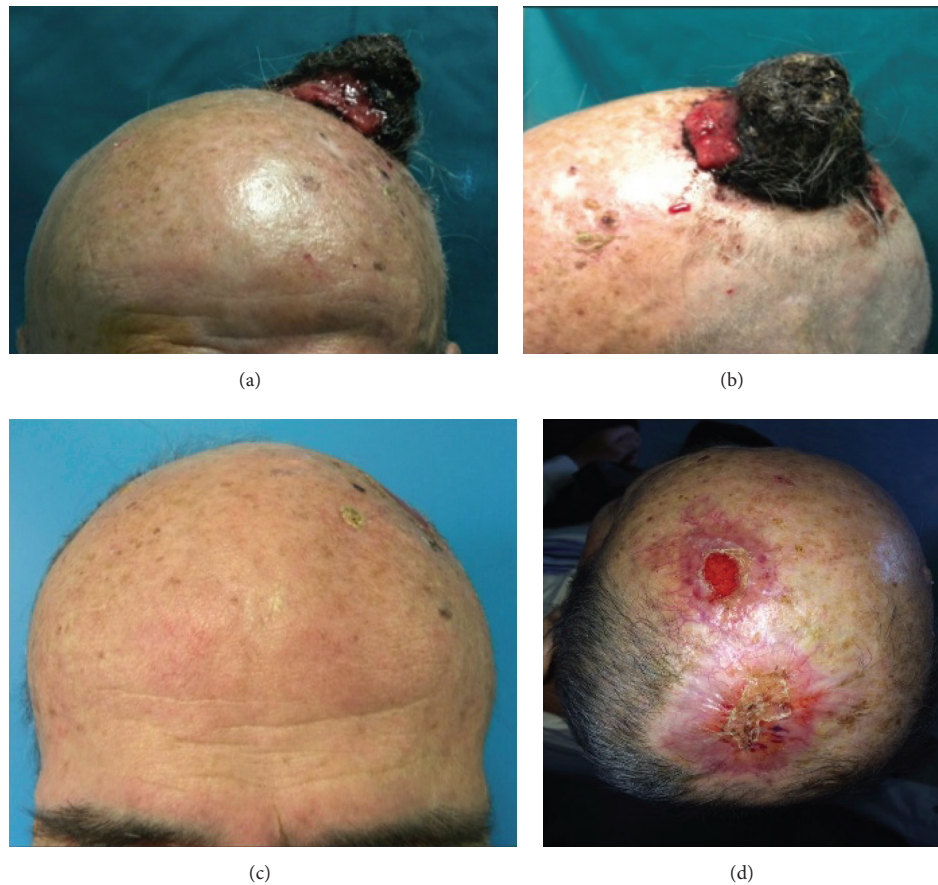

FIGURE 7: Patient of group B: (a) preoperative appearance with big lesion, (b) detail of the lesion, (c) postoperative appearance in frontal projection after 45 days, and (d) postoperative appearance in back projection after 45 days.

during the 48 hours of postoperative period developed a haematoma, which was promptly drained without further complications, and one patient developed an ulceration of the reconstructed area and had a recurrence after radiotherapy.

The patient in group B with maximum defect size (patient 2) (Figure 8) showed 20 days postoperatively a tumor recurrence near the first lesion that we promptly removed till the galeal fascia and covered with Integra because the dimension of the defect was inferior to 15 cm^2 .

3.1. Histological Evaluation. Incisional punch biopsies (3 mm in diameter) at the level of the soft-tissue defects (after the lesion excision) were obtained from a small sample of patients at baseline, week 3, and week 12.

Microscopic evaluation of routine hematoxylin-eosin stained paraffin-derived sections was performed to morphologically verify the healing process of the loss of substance treated by Integra.

Microscopic evaluation showed a progressive process of wound reepithelialization, starting from an ulcerated area with underlying lattice partially amorphous material

(Figures 9(c) and 9(d)), proceeding through the formation of dermal granulation tissue rich in newly deposited vessels with overlying early migration of keratinocytes with switching area between skin and wound (Figure 9(a)), and finally resulting in overlying skin epidermis.

3.2. Statistical Analysis. Values are shown as mean plus standard error of mean (s.e.m.).

Results were analyzed by means of Student's *t*-test, and differences were considered statistically significant for $p < 0.05$.

4. Discussion

Reconstruction of postoncologic scalp defects especially in elderly patients with multiple comorbidities presents a challenge for the surgeon.

After excision, reconstruction of full-thickness defect can be performed with different techniques including local or locoregional flaps, free flaps, and grafts. New techniques in tissue regeneration are mostly explained in the literature,

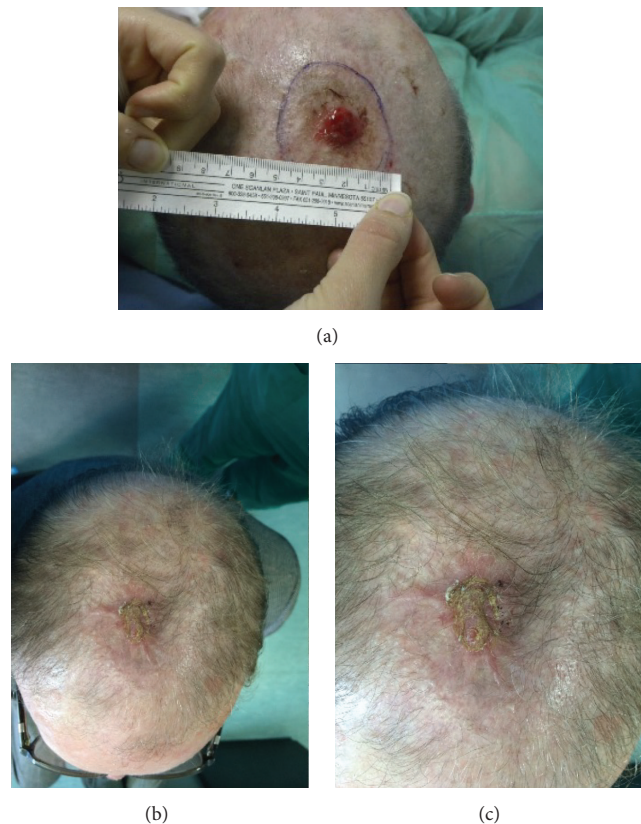

FIGURE 8: Patient number 2 of group B: (a) preoperative appearance with lesion; 85-year-old patient, affected by chronic lymphocytic leukemia, renal failure, and arterial hypertension; defect size of 65.94 cm²; (b) postoperative appearance after reconstruction with pericranial local flap and Integra. After 20 days from surgery the patient had a local recurrence promptly excised and covered with DRT. Initial lesion healed and area of the recurrence not yet healed; (c) detail of lesion.

but there are no articles concerning the possible use of Integra.

The reconstruction of scalp defects is challenging especially in lesions where the bone is exposed. Coverage of the bone with full-thickness skin graft after its burning is a valid technique but not always durable and subsequently radiotherapy can lead to graft ulceration.

Skin graft contraction can lead to adjacent structures distortion with tumor surveillance problems. Without good vascular support, full-thickness skin graft can necrotize and can give coverage only for small areas with an aspect similar to a patch [22].

In our study we decided to use a pericranial locoregional flap to cover the bone in defect >20 cm² because Integra can survive in well-vascularized areas: the periosteum, in fact, is an essential tissue for the healing of wound bed where bone is exposed. The possibility of survival of the graft on the bone without periosteum is almost none [29].

Burning the bone with drill is unreliable and the extension of the neo vascularization is unpredictable. The process of capillaries invasion of the dermal matrix comes from the bed and from the margins of the wound; without periosteum

the healing process comes only from the margins of the wound [30].

For all these reasons we chose to cover the exposed bone of the scalp with a full vascularized pericranial flap. Other advantages of bone coverage with pericranial flap and Integra in scalp large defect are the flexibility and pliability of the reconstructed area compared to the fixity of Integra apposed straight to the bone in case of survival of the template [10].

Integra Dermal Regeneration Template consists of a two-layer skin regeneration system. The outer layer is a thin silicone film that acts as the patient's epidermis. The inner layer is made of a complex matrix of cross-linked fibers that acts as a scaffold for regeneration of dermal skin cells. Integra coverage reduces the scar contraction and the development of hypertrophic scar.

We observed in our results that the mean postoperative reepithelization time was 42.5 ± 6.4 (SD) for both group A and group B; this result is essential to understand the basic importance of locoregional pericranial flap to cover the bone avoiding the apposition of dermal substitute straight to the bone. In fact this flap can guarantee the vascularization for the integration of the template and the subsequent growth of new derma.

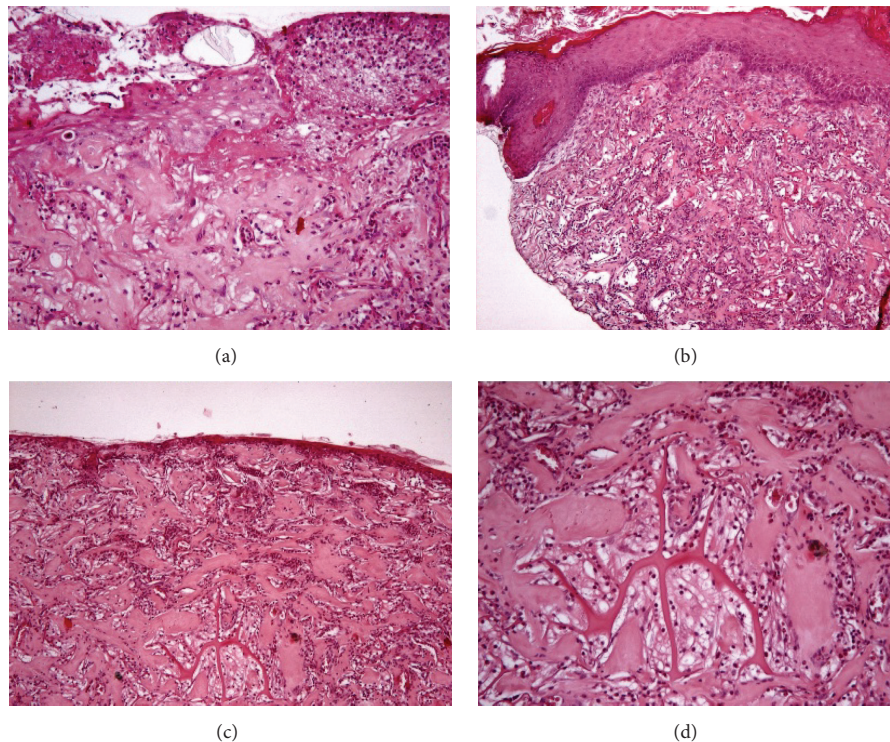

FIGURE 9: Histological analysis: (a) switching between skin covered by skin and ulcerated area, (b) side with the overlying skin epidermis, (c) ulcerated area with underlying lattice partially amorphous material, and (d) higher magnification image 1 particularly of amorphous material.

The Manchester Scar Scales for the two groups showed overlapping results: in group A the mean score was 13.5 ± 2.6 (SD), and in group B the mean score was 15.1 ± 3.3 (SD). Analyzing the results we can assume that reconstruction with Integra double regeneration template in small and large defect sizes can guarantee good scars in terms of color (normal or slight mismatch), skin texture (matte), contour (flush with surrounding skin), distortion (none or mild), and texture (just palpable). The patient's evaluation of the scars in groups A and B was sufficient with a mean result of the VAS of 5.

In our study we chose a healing for second intention for our patient because we did not cover the new derma with skin graft after silicone removal; we preferred this solution to avoid a secondary surgery for the patient and to evaluate the result of healing for second intention.

As shown in other studies Integra sometimes may tend to give hyperpigmented scars; hyperpigmentation may be attributed to an inflammatory reaction combined to erythrocytes extravasation which can be treated with IPL [31].

In our study we treated only elderly patients and the majority of them were bold: this condition has to be evaluated considering that Integra does not support a regrowth of hair in the treated area.

Use of Integra in postoncologic scalp defects offers significant advantages: immediate coverage while waiting for histological exam, thick and durable coverage, morbidity

reduction of donor site, immediate accessibility of the product, and good cosmetic result of the reconstructed area.

5. Conclusions

In our work we obtained a safe reconstruction, easy to realize, durable, and with favorable and predictable result.

The reconstructed tissue was flexible, long-lasting, uniform in texture, and radiotherapy stable.

Comparing to the reconstruction using only skin graft we observed less contraction or distraction of the tissue and we did not observe hypertrophic scar either.

In conclusion we can assume that the reconstruction with local pericranial flap is a valid technique to guarantee the attachment of the Dermal Regeneration Template in large defect of the scalp with an acceptable functional and aesthetic outcome.

Ethical Approval

This study is part of a research project approved by Tor Vergata University, and all procedures were performed under written patient informed consent and according to the guidelines of the local committee on human research.

Conflict of Interests

There is no conflict of interests.

References

- [1] S. N. Snow, M. A. Stiff, R. Bullen, F. E. Mohs, and W.-H. Chao, "Second-intention healing of exposed facial-scalp bone after Mohs surgery for skin cancer: review of ninety-one cases," *Journal of the American Academy of Dermatology*, vol. 31, no. 3 I, pp. 450–454, 1994.
- [2] A. P. Cruz, R. M. Campbell, C. S. Perlis, and R. G. Dufresne Jr., "Double purse-string closure for scalp and extremity wounds," *Dermatologic Surgery*, vol. 33, no. 3, pp. 369–373, 2007.
- [3] K. Onishi, Y. Maruyama, A. Hayashi, and K. Inami, "Repair of scalp defect using a superficial temporal fascia pedicle VY advancement scalp flap," *British Journal of Plastic Surgery*, vol. 58, no. 5, pp. 676–680, 2005.
- [4] J. Murtagh, "The rotation flap," *Australian Family Physician*, vol. 30, no. 10, article 973, 2001.
- [5] T. M. Shin and J. S. Bordeaux, "Repair of a large, full-thickness scalp defect with exposed bone using a thin transposition flap," *Dermatologic Surgery*, vol. 39, no. 4, pp. 646–648, 2013.
- [6] A. T. Tellioglu, K. Çimen, H. I. Açar, G. Karaeminoğullari, and I. Tekdemir, "Scalp reconstruction with island hair-bearing flaps," *Plastic and Reconstructive Surgery*, vol. 115, no. 5, pp. 1366–1371, 2005.
- [7] H. Ebihara and Y. Maruyama, "Free abdominal flaps: variations in design and application to soft tissue defects of the head," *Journal of Reconstructive Microsurgery*, vol. 5, no. 3, pp. 193–201, 1989.
- [8] G. L. Borah, D. A. Hidalgo, and P. D. Wey, "Reconstruction of extensive scalp defects with rectus free flaps," *Annals of Plastic Surgery*, vol. 34, no. 3, pp. 281–287, 1995.
- [9] Ö. Özkan, O. K. Coskunfirat, H. E. Özgentas, and A. Derin, "Rationale for reconstruction of large scalp defects using the anterolateral thigh flap: structural and aesthetic outcomes," *Journal of Reconstructive Microsurgery*, vol. 21, no. 8, pp. 539–545, 2005.
- [10] M. Mühlstädt, C. Thomé, and C. Kunte, "Rapid wound healing of scalp wounds devoid of periosteum with milling of the outer table and split-thickness skin grafting," *British Journal of Dermatology*, vol. 167, no. 2, pp. 343–347, 2012.
- [11] I. T. Jackson, "Local flap reconstruction of defects after excision of nonmelanoma skin cancer," *Clinics in Plastic Surgery*, vol. 24, no. 4, pp. 747–767, 1997.
- [12] J. Y. Cho, Y. C. Jang, G. Y. Hur et al., "One stage reconstruction of skull exposed by burn injury using a tissue expansion technique," *Archives of Plastic Surgery*, vol. 39, no. 2, pp. 118–123, 2012.
- [13] S. R. Baker, T. M. Johnson, and B. R. Nelson, "Technical aspects of prolonged scalp expansion," *Archives of Otolaryngology—Head and Neck Surgery*, vol. 120, no. 4, pp. 431–436, 1994.
- [14] C. J. Arpey, "Random-pattern flaps," in *Cutaneous Surgery. Illustrated and Practical Approach*, C. J. Arpey, D. C. Whitaker, and M. J. O'Donnell, Eds., p. 222, McGraw-Hill, New York, NY, USA, 1997.
- [15] T. E. Rohrer, J. L. Cook, and T. H. Nguyen, *Flaps and Grafts in Dermatologic Surgery*, W.B. Saunders, Philadelphia, Pa, USA, 2008.
- [16] J. S. Wilensky, A. H. Rosenthal, C. R. Bradford, and R. S. Rees, "The use of a bovine collagen construct for reconstruction of full-thickness scalp defects in the elderly patient with cutaneous malignancy," *Annals of Plastic Surgery*, vol. 54, no. 3, pp. 297–301, 2005.
- [17] I. V. Yannas and J. F. Burke, "Design of an artificial skin: I. Basic design principles," *Journal of Biomedical Materials Research*, vol. 14, no. 1, pp. 65–81, 1980.
- [18] I. V. Yannas, J. F. Burke, P. L. Gordon, C. Huang, and R. H. Rubenstein, "Design of an artificial skin. II. Control of chemical composition," *Journal of Biomedical Materials Research*, vol. 14, no. 2, pp. 107–132, 1980.
- [19] N. Dagalakakis, J. Flink, P. Stasikelis, J. F. Burke, and I. V. Yannas, "Design of an artificial skin. Part III. Control of pore structure," *Journal of Biomedical Materials Research*, vol. 14, no. 4, pp. 511–528, 1980.
- [20] J. F. Burke, O. V. Yannas, W. C. Quinby Jr., C. C. Bondoc, and W. K. Jung, "Successful use of a physiologically acceptable artificial skin in the treatment of extensive burn injury," *Annals of Surgery*, vol. 194, no. 4, pp. 413–428, 1981.
- [21] E. Komorowska-Timek, A. Gabriel, D. C. Bennett et al., "Artificial dermis as an alternative for coverage of complex scalp defects following excision of malignant tumors," *Plastic and Reconstructive Surgery*, vol. 115, no. 4, pp. 1010–1017, 2005.
- [22] M. A. A. Khan, S. N. Ali, M. Farid, M. Pancholi, S. Rayatt, and L. H. Yap, "Use of dermal regeneration template (Integra) for reconstruction of full-thickness complex oncologic scalp defects," *The Journal of Craniofacial Surgery*, vol. 21, no. 3, pp. 905–909, 2010.
- [23] B. Corradino, S. Di Lorenzo, A. A. L. Barone, E. Maresi, and F. Moschella, "Reconstruction of full thickness scalp defects after tumour excision in elderly patients: our experience with Integra dermal regeneration template," *Journal of Plastic, Reconstructive and Aesthetic Surgery*, vol. 63, no. 3, pp. e245–e247, 2010.
- [24] M. J. Orseck, M. G. Trujillo Jr., and E. F. Ritter, "Screw fixation of dermal regeneration template for scalp reconstruction," *Annals of Plastic Surgery*, vol. 68, no. 5, pp. 457–460, 2012.
- [25] J. Faulhaber, M. Felcht, G. Teerling et al., "Long-term results after reconstruction of full thickness scalp defects with a dermal regeneration template," *Journal of the European Academy of Dermatology and Venereology*, vol. 24, no. 5, pp. 572–577, 2010.
- [26] E. Beausang, H. Floyd, K. W. Dunn, C. I. Orton, and M. W. J. Ferguson, "A new quantitative scale for clinical scar assessment," *Plastic and Reconstructive Surgery*, vol. 102, no. 6, pp. 1954–1961, 1998.
- [27] E. C. Huskisson, "Visual analogue scales," in *Pain Measurement and Assessment*, R. Melzack, Ed., pp. 33–37, Raven Press, New York, NY, USA, 1983.
- [28] C. Roques and L. Téot, "A critical analysis of measurements used to assess and manage scars," *International Journal of Lower Extremity Wounds*, vol. 6, no. 4, pp. 249–253, 2007.
- [29] C. Dalay, E. Kesiktaş, M. Yavuz, G. Ozerdem, and S. Acarturk, "Coverage of scalp defects following contact electrical burns to the head: a clinical series," *Burns*, vol. 32, no. 2, pp. 201–207, 2006.
- [30] X. Chen, H. Chen, and G. Zhang, "Management of wounds with exposed bone structures using an artificial dermis and skin grafting technique," *Journal of Plastic, Reconstructive and Aesthetic Surgery*, vol. 63, no. 6, pp. e512–e518, 2010.
- [31] M. Felcht, W. Koenen, G. Sassmann, S. Goerdt, and J. Faulhaber, "Two-stage reconstruction of head and neck defects after tumor resection with a dermal regeneration template," *Journal of Cutaneous Medicine and Surgery*, vol. 15, no. 5, pp. 259–265, 2011.

